RESEARCH ARTICLE

Accuracy of Frozen Section Analysis of Sentinel Lymph Nodes for the Detection of Asian Breast Cancer Micrometastasis -Experience from Pakistan

Atif Ali Hashmi¹*, Naveen Faridi¹, Amna Khurshid¹, Hanna Naqvi¹, Babar Malik², Faisal Riaz Malik³, Zubaida Fida¹, Shafaq Mujtuba¹

Abstract

Background: Intraoperative sentinel lymph node biopsy has now become the standard of care for patients with clinically node negative breast cancer for diagnosis and also in order to determine the need for immediate axillary clearance. Several large scale studies confirmed the diagnostic reliability of this method. However, micrometastases are frequently missed on frozen sections. Recent studies showed that both disease free interval and overall survival are significantly affected by the presence of micrometastatic disease. The aim of this study was to determine the sensitivity and specificity of intraoperative frozen section analysis of sentinel lymph nodes (SLNs) for the detection of breast cancer micrometastasis and to evaluate the status of non-sentinel lymph nodes (non-SLNs) in those patients subjected to further axillary sampling. Materials and Methods: We performed a retrospective study on 154 patients who underwent SLN biopsy from January 2008 till October 2011. The SLNs were sectioned at 2 mm intervals and submitted entirely for frozen sections. Three levels of each section submitted are examined and the results were compared with further levels on paraffin sections. Results: Overall 40% of patients (62/154) were found to be SLN positive on final (paraffin section) histology, out of which 44 demonstrated macrometastases (>2mm) and 18 micrometastases (<2mm). The overall sensitivity and specificity of frozen section analysis of SLN for the detection of macrometastasis was found to be 100% while those for micrometastasis were 33.3% and 100%, respectively. Moreover 20% of patients who had micrometastases in SLN had positive non-SLNs on final histology. Conclusions: Frozen section analysis of SLNs lacks sufficient accuracy to rule out micrometastasis by current protocols. Therefore these need to be revised in order to pick up micrometastasis which appears to have clinical significance. We suggest that this can be achieved by examining more step sections of blocks.

Keywords: Micrometastasis - sentinel lymph node biopsy - breast cancer - frozen section

Asian Pacific J Cancer Prev, 14 (4), 2657-2662

Introduction

Breast cancer has proffered as a serious public health dilemma for many years and has romped havoc with life of many patients. It is the leading cause of cancer morbidity and mortality among women all over the world. The reported incidence of reproductive age breast cancer is highest globally (Bhurgri et al., 2007). In Karachi, it annals for one thirds of female malignancies. This actuality has established major concerns regarding the clinical management of breast cancers. Axillary lymph node metastasis is the most important prognostic factor in breast cancer and therefore has major clinical implication on its management (Fisher et al., 1983).

Sentinel lymph node (SLN) biopsy became standard of care for clinically node negative breast cancer patients

because it has significantly reduced the morbidity of breast surgery (Giuliano et al., 1994; Veronesi et al., 1997). This technique involves the identification of first node(s) draining the tumor area by the introduction of a vital blue dye or radio-labelled substance. SLNs are examined by frozen section or imprint cytology and if they are positive for malignancy, axillary lymph node dissection (ALND) is carried out in same period of time. On the other hand if they are negative for tumor, the probability of tumor metastasis in non-sentinel lymph nodes (non-SLN) is very low (Veronesi et al., 1999; Viale et al., 1999), so surgeons can relinquish the ALND procedure. However limited axillary sampling can be done if the index of suspicion is high.

The American Joint Committee on Cancer (Edge et al., 2010) classified tumor deposits of less than 2 mm in

¹Department of Histopathology, Liaquat National Hospital and Medical College, Karachi, ²Department of Medical Oncology, Sindh Institute of Urology and Transplantation, ³Department of Pathology and Microbiology, Aga Khan University Hospital, Pakistan *For correspondence: doc_atif2005@yahoo.com

Atif Ali Hashmi et al

diameter in SLNs into micrometastasis and isolated tumor cells (ITCs). Micrometastasis is defined as metastasis that are larger than 0.2 mm in diameter but 2 mm or smaller, denoted as lymph node positive (pN1mi), whereas Isolated tumor cells are defined as tumor cell clusters that are more than 0.2 mm in largest diameter and are denoted as lymph node negative [pN0(i+)]. Tumor deposits which measure more than 2 mm are referred as macrometastasis.

Although SLN biopsy has contributed to conspicuous decrease in the overall morbidity of breast surgery, however a consensus has not been reached regarding its standardization. This is primarily because the clinical significance of previously unrecognized micrometastasis is still unclear. The sensitivity of frozen section of SLNs in the detection of micrometastasis also varies from institution to institution because it largely depends on the method of analysis and the extent of sampling adopted. The aim of this study is to determine the accuracy of intraoperative frozen section analysis of SLNs for the detection of breast cancer micrometastasis and to evaluate the status of non-SLNs in those patients who are subjected to further axillary sampling.

Materials and Methods

We performed a retrospective observational study on 154 patients who underwent breast surgery for clinically node negative breast cancer from January 2008 till October 2011. An approval from institutional ethical review committee was obtained antecedent to conducting the study. Informed consent from patients was obtained prior to surgery. To perform SLN biopsy procedure, lymphoscintigraphy was done. In this procedure ^{99m}Tcalbumin nanocolloid was prepared and then injected in the subareolar area of the patient. Scintigraphic imaging was acquired using gamma camera within 5 minutes after the injection. During the biopsy a gamma camera was used to determine which nodes had absorbed the radionuclide dye. These lymph nodes which may be one to several in number were labelled as SLNs; they were dissected and sent to histopathology laboratory for frozen section analysis. The received SLNs were sectioned at an interval of 2 mm and submitted entirely for frozen section. The 6-10 um thick sections were made at three levels from each piece submitted and stained with hematoxylin and eosin (H&E) stains. The frozen section results were reported as negative or positive for metastasis. In all those cases where the result of frozen section is positive for metastasis (either macro or micrometastasis) complete ALND was carried out at the same time. On the other hand when the result of frozen section was negative, patients were subjected to no further axillary sampling. After the frozen section results were reported, all pieces were paraffin embedded and one to three further levels were examined. One case of micrometastasis was also confirmed by cytokeratin (AE1/AE3) immunohistochemical stain. The results of frozen and paraffin sections were both mentioned in the final report. Furthermore histological type of tumor, extent of invasion, tumor grade and non-sentinel axillary lymph node status were also recorded.

Results

Out of 154 patients who were included in the study, 34% of patients had modified radical mastectomy, while the rest underwent breast conservation surgeries including, lumpectomy with or without axillary dissection and simple mastectomy (Figure 1). The breast cancer incidence was most common age group between 30-50 years (Figure 2). This also coincides with the national data as discussed previously.

Most of the tumors were in stage T2 range (Figure 3). Infiltrating ductal carcinoma comprised the most common subtype of the tumor accounting for 80% of the cases (Table 1) and tumors were grade II (Figure 4). The number of SLNs per patient ranged from 1 to 5 with a mean of 2.3. Overall 40.3% of cases (62/154) of SLNs were positive

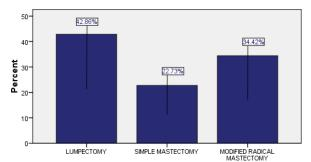

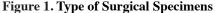

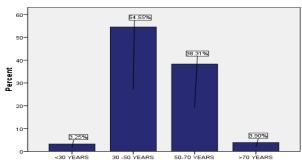

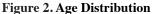

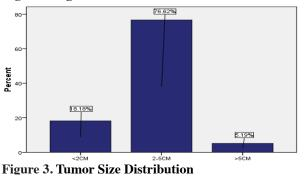

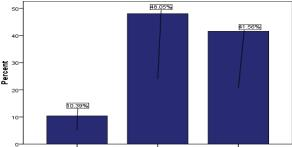

Figure 4. Tumor Grades

Frozen Section Analysis of Sentinel Lymph Nodes for Detection of Breast Cancer Micro Metastasis

on final histology out of which 44 were macrometastasis and 18 were micrometastasis.

Table 2 compares the results of frozen sections and corresponding results of paraffin sections. A total of 154 cases of SLNs were examined, out of which 50 were positive on frozen section. There were 12 cases in which frozen section results were discordant with the final paraffin section diagnosis and all these cases were that of micrometastasis.

Table 3 further emphasizes the results of SLN biopsy with breakdown of positive results into macrometastasis and micrometastasis. Its shows that all 44 cases of macrometastasis were correctly identified on frozen section, on the other hand in cases of micrometastasis 6 out of 18 cases were correctly diagnosed on frozen section and 12 cases which were labelled negative at time of frozen section, the diagnosis was changed with paraffin section results giving a false negative rate of 66.7%.

Table 3 summarizes the overall sensitivity and specificity of frozen section analysis of SLNs. The overall sensitivity is 80.6% with 100% specificity. For

Table 1. Types of Tumor

	Tumor type	n	%
Infiltrating ductal carcinoma	124	80.5	80.5
Infiltrating lobular carcinoma	2	1.3	1.3
Medullary carcinoma	2	1.3	1.3
Mucinous carcinoma	1	0.6	0.6
Tubular carcinoma	3	1.9	1.9
Metaplastic carcinoma	4	2.6	2.6
Tubulolobular carcinoma	2	1.3	1.3
Infiltrating carcinoma(cannot be speci	fied) 12	7.8	7.8
Total	154	100	100 10

Table 2. Sentinel Lymph Nodes, Frozen Section **Diagnosis vs. Paraffin Section Diagnosis**

		ffin sect Positive	tion diagnosis Negative	Total	75.0 ¹⁻ (د
Frozen section d Positive	iagnosis n Frequency	50 80.60	0	50	50.q
Negative	n	12	92	104	(v
Total	n	62	92	154	25.0

Table 3. Sentinel Lymph Nodes, Frozen Section Diagnosis vs. Paraffin Section Diagnosis with **Comparison of Macrometastasis and Micrometastasis**

			Paraffin		Total	
			Positive	Positive Negative		
Macro	ometastasis					
	Frozen Section	Positive	44		44	
Micrometastasis						
	Frozen Section	Positive	6		6	
		Negative	12		12	
	Total		18		18	
Negative Sentinel Lymph Noc		h Nodes				
	Frozen Section	Negative		92	92	
Total	Frozen Section	Positive	50	0	50	
		Negative	12	92	104	
	Total		62	92	154	

Table 4. Sensitivity and Specificity of Frozen Section **Biopsy of Sentinel Lymph Nodes**

Variable	Sensitivity	Specificity
Frozen section of sentinel lymph node biops	y 80.60%	100%
Macrometastasis	100%	100%
Micrometastasis	33.30%	100%

Table 5. Sentinel Lymph Nodes vs. Axillary (nonsentinel) Lymph Nodes

Ах	Axillary (non-sentinel) lymph nodes			
	Positive	Negative	n	
Sentinel Lymph Node	s			
Macrometastasis	19 (43.2%)	25 (56.8%)	44	
Micrometastasis	2 (20.0%)	8 (80.0%)	10	
Negative S.L.Node	es 5 (9.3%)	49 (90.7%)	54	
Total	26 (24.1%)	82 (75.9%)	108	

Table 6. Sentinel Lymph Nodes vs. Lymphovascular Invasion

	Lymphovase	Total	
	Present	Not Present	
Sentinel Lymph Nodes			
Macrometastasis	13 (29.5%)	31 (70.5%)	44
Micrometastasis	2 (20.0%)	8 (80.0%)	10
Negative S.L.Nodes	4 (7.4%)	50 (92.6%)	54
Total	19 (17.6%)	89 (82.4%)	108

macrometastasis detection the sensitivity was 100%, however in the cases of micrometastasis the sensitivity is only 33.3% with 100% specificity.

Out of total 154 patients, 108 patients underwent further axillary dissection after SLN biopsy. Table 4 0.Qhows the frequency of non CLNI metastasis in all these

shows the frequency of nor						metastasis in all these			
patient	6.3	44	10.1	ts v	20.3	d p	ositive	e SLN with	
macroi		isis		þmr	20.5	xill		section and	
.othe not		s re		d w		ign	25.0	non-SLNs.	30.0
Out of		44		þf r		heta		19 (43.2%)	
cases ł	56.3	sitiv	46.8	SL		it o		18 patients	
who ha		al di		s of	54.2	met		in SLNs, 10	
.0 had fur		killa		ecti	34. Z	hpli	31.3	of which 2	30.0
(20%)		sitiv		SL		ally		92 patients	
who ha		ativ		s, 5		nts		vent further	
O axillary		ling		f w		(9.		ere positive	
for met	31.3		38.0				31.3		30.0
Tab		hov		fre	23.7	y o		hovascular	30.0
invasio		ich		sid		s a		er of nodal	
U									

metastasis in these patients. In those patients who had positive SENs with nator of the second secon 13 (29.5寮) and 2 疑20%) cases had ly inphovascular invasion pespectively. Even in patients with negative SLNs 19 (\$7.6%) cases were positive for lymphovascular invasion. § Persistence diagnosed

Breast cancer is the most frequent cancer of women in Karach accounting for one third of cancers in women. The tumor burden of breast cancer in our population is highest in Asia (Bhurgri et al., 2006).

Discussion

SLN biopsy is an area of extensive research in the

Asian Pacific Journal of Cancer Prevention, Vol 14, 2013 2659



None

Atif Ali Hashmi et al

staging and management of breast cancer. By reducing the number of nodes to be examined, more exhaustive histopathological approach for examining SLNs become possible. Intraoperative analysis of SLNs can be done by imprint cytology or frozen sections. Frozen section evaluation is slightly superior to imprint cytology. Numerous studies evaluated the accuracy of intraoperative frozen section and the sensitivity depends on the method of examination adopted. A meta-analysis reported the sensitivity of intraoperative frozen section, ranging from 57-74% (Layfield et al., 2011). The detection rate for micrometastasis in other studies is reported to range from 9-46% (Dowlatshahi et al., 1999; Tille et al., 2009), whereas in our study the overall sensitivity was 80.6% and for micrometastasis the sensitivity was found to be 33.3%.

SLN is a very labor intensive technique but still controversies exist around its protocol. This is primarily because current data from large scale clinical trials is still insufficient to answer two central questions. First, what is the frequency of non-SLN metastasis in the absence of SLN involvement and long term axillary recurrence, and second, the clinical significance of micrometastasis and ITCs which are frequently missed on frozen sections. Regarding first, multiple studies evaluated this issue and reported the frequency of non-SLN metastasis ranging from 5-13% (Giuliano et al., 1994; Krag et al., 1998; Turner et al., 1999; Weaver et al., 2000) with negative SLNs. O'Hea et al. (1998) in a study noted involvement of non-SLNs in 5 patients with a frequency of 13%. Giuliano et al. (1994) similarly found non-SLN metastasis in 11% of cases in a study of 174 patients. In our study 5 out of 54 patients who had negative SLNs demonstrated non-SLN metastasis with a frequency of 9.3%.

The most difficult question to answer which posed frequent problems for breast surgeons, pathologists and researchers is to determine the clinical significance of micrometastasis. This is because most of the studies to date are hampered due to lack of long term follow up and short sample size in order to clearly define the clinical relevance of micrometastasis and isolated tumor cells. Cohort studies reported the survival rates in patients with micrometastasis or isolated tumor cells and found no reduced recurrence free survival (Liang et al., 2001; Chagpar et al., 2005; Fan et al., 2005; Soni et al., 2005; Imoto, 2006; Nagashima et al., 2006). On the other hand two studies reported a higher recurrence rate for patients with micrometastasis (Rydén et al., 2007; Cox et al., 2008) They also found additional metastasis in non-SLNs.

It is well established that the need for complete ALND in T1 and T2, clinically node negative breast cancer depends on the results of sentinel lymph node biopsy, however the indications are evolving (Sanuki et al., 2013). Although there is no question on the performance of complete ALND if micrometastasis or macrometastasis are found in three or more nodes, however the need for a complete ALND in patients with a positive SLN showing micrometastases or macrometastases in less than three nodes has been argued (Carlson et al., 2011). The SLN is the sole tumor-bearing node in up to 60% of cases overall, and in almost 90% of patients harbor only micrometastatic disease. These observations have led to speculation that complete ALND may not be necessary in selected patients with a positive SLN in less than three nodes because the need for systemic therapy is established and the risk of an axillary recurrence appears to be low.

The American College of Surgeons Oncology Group (ACOSOG Z-0011) trial was designed to address the need for complete ALND for patients with T1 or T2 tumors that were clinically node negative and had less than three positive SLNs (Giuliano et al., 2010; 2011); all patients were treated with radiation to the breast. The five-year overall survival was similar whether women were treated with SLND plus ALND or with SLN biopsy alone (91.9 versus 92.5 percent, respectively). Recurrence rates in the ipsilateral axilla were similar between the two arms with four recurrences (0.9%) in the SLN biopsy alone arm compared with two recurrences (0.5%) in the ALND arm.

The International Breast Cancer Study Group trial 23-01 (IBCSG 23-01) randomized patients with SLN micrometastases (<2 mm) and primary tumors <5 cm in size to either completion ALND or SLN biopsy alone (Galimberti V;International Breast Cancer Study Group Trial 23-01).The study included 931 patients. With a median follow-up of 49 months, there was no significant difference in disease free survival rate for patients treated with an ALND compared with those treated with a SLN biopsy alone (87 versus 92%). There was no significant difference in overall survival rate for patients treated with an ALND compared with those treated with a SLN biopsy (97.6 versus 98.0%).

In 2013, we are still debating and trying to understand the clinical significance of micrometastasis in breast SLNS. In an analysis of population-based data from the National Cancer Institute's Surveillance, Epidemiology, and End Results (SEER) national cancer database showed that the presence of micrometastasis in lymph nodes is associated with an overall decrease in survival at 10 years of 1% for T1, 6% for T2, and 2% for T3 breast cancers when compared to patients with negative axillary nodes (Chen et al., 2007). As new more and more studies are coming up regarding prognostic value of micrometastasis, our study also showed non-SLN involvement in 2 cases (20%) with micrometastatic disease in SLN and 5 cases (9.3%) with negative SLNs. Therefore we suggest that more intensified pathological assessment of SLNS need to be done.

In our study we have not performed molecular studies on SLNs to detect micrometastasis/ITCs due to unavailability of this facility at our setup. Considering the existing controversy about significance of micrometastasis, reverse transcriptase – polymerase chain reaction (RT – PCR) which having been studied for several years is still not recommended for detecting micrometastasis/ITCs in axillary lymph nodes. Moreover in our study, immunohistochemical stains were not performed on SLNs in every case, which may be the reason why ITCs were not detected in any case.

There is no standard agreement regarding how to examine SLNs and institutions have developed their own in-house protocols to evaluate SLNs. AJCC does not specify a grossing protocol for SLN biopsy. According to College of American Pathologists and American Society of Clinical Oncology guidelines, SLNs should be sliced at an interval of 2 mm and one level should be examined from each block. This protocol is particularly designed for the detection of macrometastasis. However they stated that, the detection of micrometastasis can be enhanced by examining more step sections of the block.

Although large scale clinical trials to determine the clinical significance of occult metastasis are underway but it seems likely from the results of a few recent studies that micrometastasis do appear to have clinical significance and impact on long term survival. Detection of micrometastasis in SLN is a grave challenge but hypothetically speaking its detection can be enhanced by examining whole SLN at predetermined intervals.

In conclusion, frozen section analysis of SLNs lacks sufficient accuracy to rule out micrometastasis by current protocols which include examining sections at an interval of 2 mm. Presence of micrometastasis in SLNs appears to increase the likelihood of positive non-SLNs and perhaps the risk of axillary recurrence and long term disease free survival. Examining more step sections or perhaps whole node at evenly spaced levels (200- to 500-um) can increase the sentisitivity of frozen section for the detection of micrometastasis. However more large scale prospective studies are needed to prove the clinical significance of micrometastasis, so that a standard protocol can be devised for SLN evaluation.

References

- Bhurgri Y, Bhurgri A, Nishter S, et al (2006). Pakistan country profile of cancer and cancer control 1995-2004. *J Pak Med Assoc*, **56**, 124-30.
- Bhurgri Y, Kayani N, Faridi N, et al (2007). Patho-epidemiology of breast cancer in Karachi "1995-1997". *Asian Pac J Cancer Prev*, **8**, 215-20.
- Carlson GW, Wood WC (2011). Management of axillary lymph node metastasis in breast cancer: making progress. *JAMA*, **305**, 606.
- Chagpar A, Middleton LP, Sahin AA, et al (2005). Clinical outcome of patients with lymph node-negative breast carcinoma who have sentinel lymph node micrometastases detected by immunohistochemistry. *Cancer*, **103**, 1581-6.
- Chen SL, Hoehne FM, Giuliano AE (2007). The prognostic significance of micrometastases in breast cancer: a SEER population-based analysis. *Ann Surg Oncol*, **14**, 3378-84.
- Cody HS III, Borgen PI (1999). State-of-the-art approaches to sentinel node biopsy for breast cancer: study design, patient selection, technique, and quality control at Memorial Sloan-Kettering Cancer Center. *Surg Oncol*, **8**, 85-91.
- Cox CE, Kiluk JV, Riker AI, et al (2008). Significance of sentinel lymph node micrometastases in human breast cancer. *J Am Coll Surg*, **206**, 261-8.
- Dowlatshahi K, Fan M, Bloom KJ, et al (1999). Occult metastases in the sentinel lymph nodes of patients with early stage breast carcinoma: a preliminary study. *Cancer*, **86**, 990-6.
- Edge SB, Compton CC (2010). The American Joint Committee on Cancer: the 7th edition of the AJCC cancer staging manual and the future of TNM. *Ann Surg Oncol*, **17**, 1471-4.
- Fan YG, Tan YY, Wu CT, et al (2005). The effect of sentinel node tumor burden on non-sentinel node status and recurrence rates in breast cancer. *Ann Surg Oncol*, **12**, 705-11.
- Fisher B, Bauer M, Wickerham DL, et al (1983). Relation of number of positive axillary nodes to the prognosis of

- *ymph Nodes for Detection of Breast Cancer Micro Metastasis* patients with primary breast cancer. An NSABP update. *Cancer*, **52**, 1551-7.
- Galimberti V, Cole BF, Zurrida S, et al [S3-1] Update of International Breast Cancer Study Group Trial 23-01 To Compare Axillary Dissection Versus No Axillary Dissection in Patients with Clinically Node Negative Breast Cancer and Micrometastases in the Sentinel Node. http://www. abstracts2view.com/sabcs11/view.php?nu=SABCS11L_150
- Giuliano AE, Hunt KK, Ballman KV, et al (2011). Axillary dissection vs no axillary dissection in women with invasive breast cancer and sentinel node metastasis: a randomized clinical trial. *JAMA*, **305**, 569.
- Giuliano AE, Kirgan DM, Guenther JM, et al (1994). Lymphatic mapping and sentinel lymphadenectomy for breast cancer. *Ann Surg*, **220**, 391-401.
- Giuliano AE, Kirgan DM, Guenther JM (1994) Morton DL: Lymphatic mapping and sentinel lymphadenectomy for breast cancer. Ann Surg, 220, 391-8.
- Giuliano AE, McCall L, Beitsch P, et al (2010). Locoregional recurrence after sentinel lymph node dissection with or without axillary dissection in patients with sentinel lymph node metastases: the American College of Surgeons Oncology Group Z0011 randomized trial. Ann Surg, 252, 426.
- Gobardhan PD, Elias SG, Madsen EV, et al (2009). Prognostic value of micrometastases in sentinel lymph nodes of patients with breast carcinoma: a cohort study. *Ann Oncol*, **20**, 41-8.
- Imoto S, Ochiai A, Okumura C, Wada N, Hasebe T (2006). Impact of isolated tumor cells in sentinel lymph nodes detected by immunohistochemical staining. *Eur J Surg Oncol*, **32**, 1175-9.
- Krag D, Weaver D, Ashikaga T, et al (1998). Beitsch P: The sentinel node in breast cancer - a multicenter validation study. N Engl J Med, 339, 941-6.
- Layfield DM, Arawal A, Roche H, Cuttress RI (2011). Intraoperative assessment of sentinel lymph nodes in breast cancer. *Br J Surg*, **98**, 4-17
- Liang WC, Sickle-Santanello BJ, Nims TA (2001). Is a completion axillary dissection indicated for micrometastases in the sentinel lymph node. *Am J Surg*, **182**, 365-8.
- Nagashima T, Sakakibara M, Nakano S, et al (2006). Sentinel node micrometastasis and distant failure in breast cancer patients. *Breast Cancer*, **13**, 186-91.
- O'Hea BJ, Hill AD, El-Shirbiny AM, et al (1998). Sentinel lymph node biopsy in breast cancer: initial experience at Memorial Sloan-Kettering Cancer Center. *J Am Coll Surg*, **186**, 423-7.
- Rydén L, Chebil G, Sjostrom L, Pawlowski R, Jonsson PE (2007). Determination of sentinel lymph node (SLN) status in primary breast cancer by prospective use of immunohistochemistry increases the rate of micrometastases and isolated tumour cells: analysis of 174 patients after SLN biopsy. *Eur J Surg Oncol*, **33**, 33-8.
- Sanuki N, Takeda A, Amemiya A, et al (2013). Outcomes of clinically node-negative breast cancer without axillary dissection: can preserved axilla be safely treated with radiation after a positive sentinel node biopsy? *Clin Breast Cancer*, **13**, 69.
- Soni NK, Spillane AJ (2005). Experience of sentinel node biopsy alone in early breast cancer without further axillary dissection in patients with negative sentinel node. ANZ J Surg, 75, 292-9.
- Tille JC, Egger JF, Devillaz MC, Vlastos G, Pelte MF (2009). Frozen section in axillary sentinel lymph nodes for diagnosis of breast cancer micrometastasis. *Anticancer Res*, **29**, 4711-6.
- Turner RR, Ollila DW, Stern S, Giuliano AE (1999). Optimal histopathologic examination of the sentinel lymph node

Atif Ali Hashmi et al

- for breast carcinoma staging. *Am J Surg Pathol*, **23**, 263-7. Veronesi U, Paganelli G, Galimberti V, et al (1997). Sentinel node biopsy to avoid axillary dissection in breast cancer with clinically negative lymph-nodes. *Lancet*, **349**, 1864-7.
- Veronesi U, Paganelli G, Viale G, et al (1999). Sentinel lymph node biopsy and axillary dissection in breast cancer: results in a large series. *J Natl Cancer Inst*, **91**, 368-73.
- Viale G, Bosari S, Mazzarol G, et al (1999). Intraoperative examination of axillary sentinel lymph nodes in breast carcinoma patients. *Cancer*, **85**, 2433-8.
- Weaver DL, Krag DN, Ashikaga T, Harlow SP (2000). O'Connell M: Pathologic analysis of sentinel and nonsentinel lymph nodes in breast carcinoma: a multicenter study. *Cancer*, 88, 1099-107.



100.0

75.0

50.0

25.0

0

