

## RESEARCH ARTICLE

# HPV-Associated p16<sup>INK4A</sup> Expression and Response to Therapy and Survival in Selected Head and Neck Cancers

Gul Kanyilmaz<sup>1\*</sup>, Ozgur Ekinçi<sup>2</sup>, Akmansu Muge<sup>3</sup>, Sevinc Celik<sup>4</sup>, Furkan Ozturk<sup>5</sup>

### Abstract

**Background:** Development of squamous cell cancer of head and neck (SCCHN) is associated with human papillomavirus (HPV) infection, which in turn is closely related with expression of p16<sup>INK4A</sup>. Loss of p16<sup>INK4A</sup> expression by deletion, mutation, or hypermethylation is common in SCCHN. We here evaluated p16<sup>INK4A</sup> as a prognostic marker of treatment response and survival in our SCCHN patients with laryngeal, hypopharyngeal or nasopharyngeal cancers. **Materials and Methods:** 131 patients diagnosed with SCCHN between January 2, 2006 and July 17, 2010 were examined for p16<sup>INK4A</sup>. The median age was 60 years (15-82 years). Fifty one patients were stage I-II and 80 were stage III-IV. Immunohistochemical expression of p16<sup>INK4A</sup> was analyzed in pretreatment paraffin-embedded tumor blocks. The influence of p16<sup>INK4A</sup> status on disease-free survival, and overall survival after treatment was evaluated. **Results:** P16<sup>INK4A</sup> positivity was found in 58 patients (44%). Tumor-positivity for p16<sup>INK4A</sup> was correlated with improved disease free survival (70.1 months vs 59 months) and improved overall survival (2, 3 and 5-year values; 77% vs 72%, 70% vs 63% and, 63% vs 55%; respectively). On multivariate analysis, stage was determined as independent prognostic factor for disease-free survival. **Conclusions:** Stage was the major prognostic factor on treatment response and survival in our patients. P16<sup>INK4A</sup> status predicts better outcome in laryngeal, hypopharyngeal or nasopharyngeal cancer cases treated with surgery plus adjuvant radiochemotherapy as well as with definitive radiation therapy and/or chemotherapy.

**Keywords:** p16 INK4a - hpv - head and neck cancer - radiotherapy - outcome

*Asian Pac J Cancer Prev*, 16 (1), 253-258

### Introduction

The correlation between human papillomavirus (HPV) and head and neck cancer was first suggested in the late 1980s. The first report demonstrated that, seven tongue base cancers, three of them being HPV-positive (Villiers et al., 1985). In following years, many studies published which shows a various number of HPV-positive cases in squamous cell cancer of the head and neck cancers (SCCHN) more common in oral cavity and oropharyngeal cancers (Elongo et al., 2011; Huang et al., 2012; Ahmed et al., 2012; Rushatamukayanunt et al., 2014).

Recent studies showed that in SCCHN with HPV-positive tumors have distinct clinicopathologic behavior (Gillison et al., 2000; Dahlstrand et al., 2008; Huang et al., 2014). HPV-positive patients tend to be younger age, lower exposure to tobacco and alcohol and also they have more advanced stages (Gillison et al., 2000; Huang et al., 2012). These biologic differences impact the prognosis of HPV-positive SCCHN patients and they have a better prognosis compared with patients with HPV-negative tumors (Licitra et al., 2006; Kumar et al., 2008; Fakhry et

al., 2008; Lassen et al., 2009; Huang et al., 2012).

Approximately 90% of HPV-positive SCCHN are infected with high-risk HPV 16 (Gillison et al., 2000; Elongo et al., 2011). HPV-positive SCCHN are characterised by high expression of the p16<sup>INK4A</sup> tumor suppressor protein and also named cyclin-dependent kinase inhibitor 2A (CDKN2A) (Licitra et al., 2006; Kumar et al., 2008; Fakhry et al., 2008; Lassen et al., 2009; Rushatamukayanunt et al., 2014). Viral oncoproteins E6 and E7 cause to inactivation of p53 and retinoblastoma (Rb) tumor suppressor gene functions and this situation up-graded CDKN2A gene activation and increased expression of p16<sup>INK4A</sup> (Mantovani et al., 2001; Munger et al., 2001; Rushatamukayanunt et al., 2014).

Base on these findings p16<sup>INK4A</sup> positivity considered as a biomarker for tumors origin clinically and oncogenetically correlate with HPV infections. Several studies determined this issue and they found p16<sup>INK4A</sup> usefull surrogate biomarker for HPV-associated disease in SCCHN (Smeets et al., 2007; Klussmann et al., 2009; Ahmed et al., 2012).

With the present study we aimed to evaluate our

<sup>1</sup>Department of Radiation Oncology, Faculty of Medicine, Necmettin Erbakan University, Konya, <sup>2</sup>Department of Pathology, <sup>3</sup>Department of Radiation Oncology, Faculty of Medicine, Gazi University, Ankara, <sup>4</sup>Department of Pathology, Faculty of Medicine, Corum Hitit University, Corum, <sup>5</sup> Department of Radiation Oncology Van Education and Research Hospital, Van, Turkey \*For correspondence: drgulgun@yahoo.com

institutional series of SCCHN treated with radiotherapy, the impact of HPV-associated tumor cell p16<sup>INK4A</sup> expression on response to therapies and treatment outcomes including disease-free survival (DFS) and overall survival (OS).

**Materials and Methods**

*Patients and Tissues*

We retrospectively analyzed the data of patients who have been treated between January 2006 and July 2010 at the Radiation Oncology Department of Gazi University Medical School. Tissue samples of clinico-pathologically confirmed, one hundred thirty-one patients with SCCHN were obtained. Oral cavity and oropharynx cancers were excluded from this study. All the informations e.g., history, tumor location, tumor size, histology, grade, stage, nodal involvement, p16<sup>INK4A</sup> status and treatment were collected from patient’s medical and pathological records.

The anatomical location of primary tumors were as follows: larynx (n=103), nasopharynx (n=19), and hypopharynx (n=9). The patients treated with curatively intents were included in this study. Treatment modality of these patients were based on interdisciplinary advice. The patients were treated with primary or postoperatively; conventionally fractionated radiotherapy (RT) or radiochemotherapy (RCT). The radiation dose of primary tumor and pathological lymph nodes were 68-70 Gy in 34 to 35 fractions. Clinically uninvolved regional lymph node doses were up to 50 Gy.

For this study, all events were retrospectively examined for details about locoregional control and distant metastasis during the follow-up. The survival state was last updated on November 13, 2013. Overall survival was measured to date of death. Disease-free survival was measured to date of first treatment failure or death.

*Immunohistochemical p16 analysis*

Immunohistochemical staining for p16 protein was performed on 4-µm-thick formalin-fixed paraffin-embedded tissue sections with CINtec® p16 Histology kit (Ventana Medical Systems), a monoclonal anti-p16<sup>INK4A</sup> antibody clone E6H4. The immunostaining procedure was carried out using an automated system (Ventana Medical Systems). Positive tissue controls were included in each assay. The paraffin sections of cervical biopsy with high-grade squamous intraepithelial lesion were used as positive tissue control. After immunostaining, tissue sections were evaluated by 2 pathologists. Either nuclear staining only or nuclear and cytoplasmic staining were regarded as positive.

*Statistical methods*

Statistical analyses were computed using SPSS version 18. Comparison of p16<sup>INK4A</sup>- positive or p16<sup>INK4A</sup>- negative tumors with clinico-pathological variables were done by using the Chi-square test. Actuarial survival curves were obtained by using Kaplan-Meier plots and long-rank test. Cox regression analysis was performed to evaluate the

**Table 1. Clinico-Pathologic Characteristics of HNSCC Patients**

	All patients (n=131)		P16INK4A-positive (n=58)		P16INK4A-negative (n=73)		p <sup>a</sup>
	n	%	n	%	n	%	
Age (years)							
Median	60		60		59		ns
Range	(15-82)		(15-70)		(17-82)		
Age ≤55	53	40	25	43	28	38	ns
>55	78	60	33	57	45	62	
Gender							0.01
Female	15	11	11	18	4	5	
Male	116	89	47	82	69	95	
Primary site							ns
Larynx	103	78	46	79	57	78	
Hypopharynx	9	6	3	5	6	8	
Nasopharynx	19	16	9	16	10	14	
T-stage <sup>b</sup>							ns
T1-2	67	51	30	52	37	50	
T3-4	64	49	28	48	36	50	
N-stage <sup>b</sup>					ns		
N0	78	60	32	55	46	63	
N1-3	53	40	26	45	27	37	
TNM-stage <sup>b</sup>							ns
I-II	51	39	21	36	30	41	
III-IV	80	61	37	64	43	59	
Tumour differentiation							ns
Well or moderate	110	84	47	81	63	86	
Poor	21	16	11	19	10	14	
Cigarette							ns
Yes	96	73	45	77	53	72	
No	35	27	13	23	29	28	
Alcohol							ns
Yes	14	10	5	9	9	12	
No	117	90	53	91	64	88	

<sup>a</sup>Chi-square test for comparison between P16INK4A- positive and P16INK4A- negative tumours; <sup>b</sup>International Union of Cancer Research (UICC) 1982. Classification



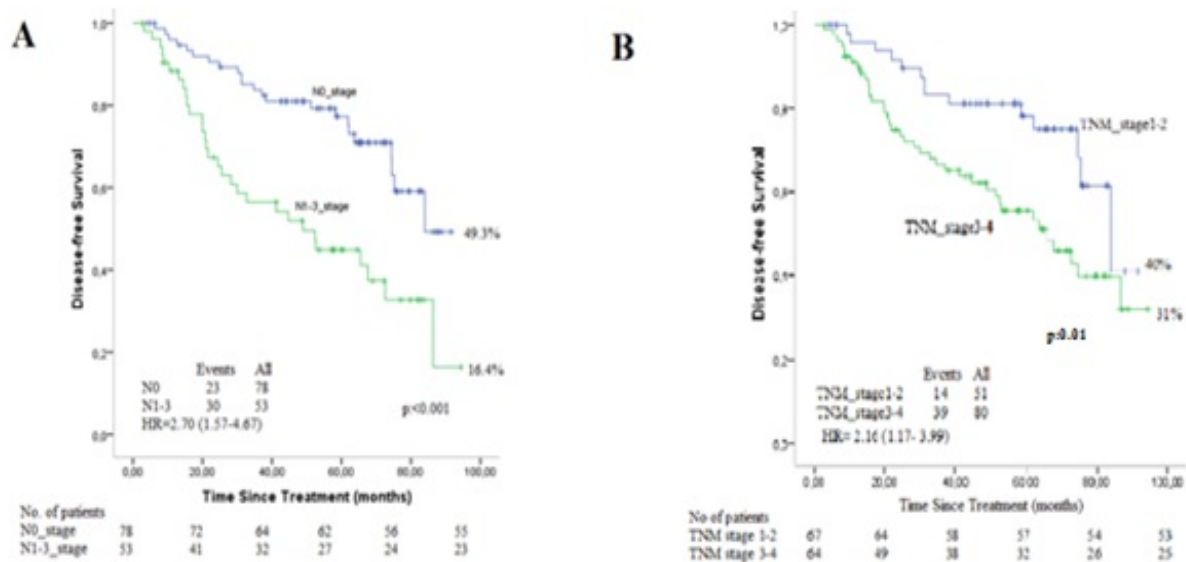

**Figure 1. (A) Actuarial Estimated Disease-Free Survival Rates in Patients with N0 stage vs NI-III Stage Patients and (B) TNM Stage I-II vs TNM Stage III-IV**



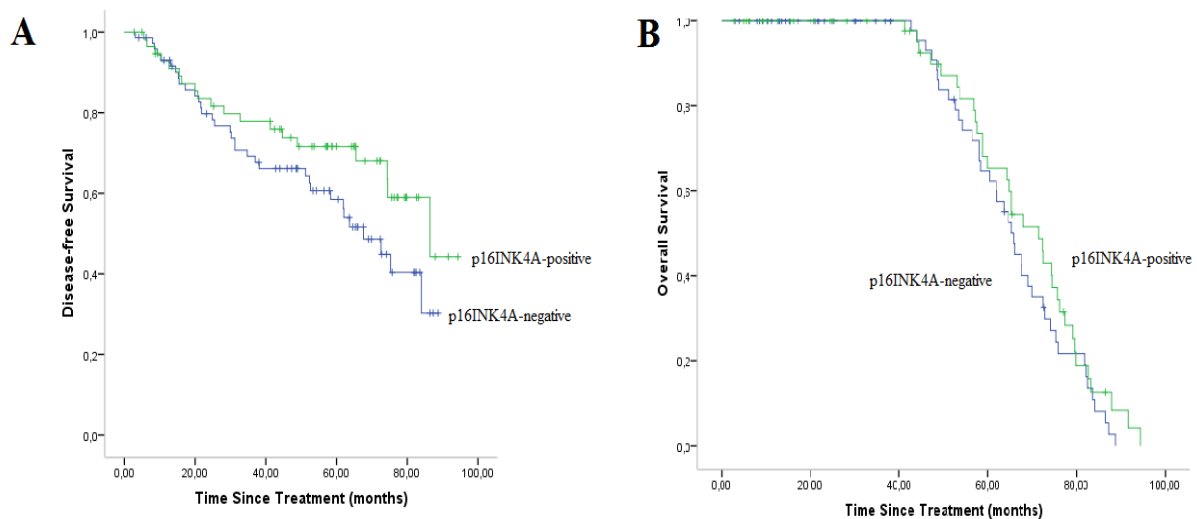

**Figure 2. The Kaplan-Meier Curves for DFS (A) and OS (B) with regard to p16<sup>INK4A</sup>**

multivariate comparisons, with an estimated hazard ratio (HR) and 95% confidence interval (CI). All statistics were two-tailed, and the chosen significance level was 5%.

## Results

In total, 131 patients were included in this study, 15 was female (11%) and 116 was male (89%). Median age of patients was 60 years (range; 15-82 years). One hundred three patients (78%) were larynx, 19 patients (16%) were nasopharynx and 9 patients (6%) were hypopharynx cancer. Fifty one (39%) patients were had TNM-stage I-II and 80 patients (61%) were had TNM-stage III-IV tumor.

The characteristics of patient and tumor are shown in Table 1. Of the 131 patients, 58 were p16<sup>INK4A</sup>-positive. There were significantly more women in p16<sup>INK4A</sup>-positive group (p:0.01). The median age of p16<sup>INK4A</sup>-positive group was 60 years and p16<sup>INK4A</sup>-negative group was 59. The distribution of tumor location was similar between these groups. Furthermore p16<sup>INK4A</sup>-positive tumors had been more advanced nodal (N)-stage (45% vs 37%) than p16

<sup>INK4A</sup>-negative tumors. However there was no difference in tumor (T)-stage. p16<sup>INK4A</sup>-positive tumors were associated with a slightly higher TNM-stage compared with p16<sup>INK4A</sup>-negatives (64% vs 59%). Otherwise there were no differences in tumor differentiation, cigarette status, and alcohol use between these groups.

Median follow-up time was 52.6 months (range; 2.7- 94.3 months). At the time of follow-up; 74 patients (56.4%) survived; 53 patients (40.4%) died because of the disease; and the 4 patients (0.03%) died because of another cause (cause of myocardial infarction). In total, mean OS of patients was 67.1 months. Mean DFS of patients was 64.9 months.

The N0 stage subgroup (78 of 131 patients; 60%) was compared to NI-III stage (53 of 131 patients; 40%). Mean DFS was 72.6 months in N0 stage, 51.1 months in NI-III stage. The results are statistically significant (p<0.001). Two, 3, and 5 year values were; 90%, 83%, 77% and 67%, 56%, 44%; respectively.

Similarly, patients with TNM stage I-II subgroup (67 of 131 patients; 51%) was compared with TNM stage III-

IV subgroup (64 of 131 patients; 49%). Mean DFS was 73.08 months in TNM stage I-II, 58.68 months in TNM stage III-IV. Two, 3, and 5 year values were; 91%, 83%, 78% and 74%, 66%, 55%; respectively. The results are statistically significant ( $p:0.01$ ). The Kaplan-Meier curves for DFS and OS, depending for N-stage and TNM-stage was shown in Figure 1.

There were no statistically significant difference in survival according to patient age, gender, primer tumor site, T-stage, tumor differentiation, cigarette and alcohol status between the patients. Also the female gender, the younger age, the earlier T-stage (TI-II stage), the lower use of cigarette and alcohol were association with higher DFS and OS.

When we compared survival outcomes according to variable of the p16<sup>INK4A</sup> status of patients; we obtained that p16<sup>INK4A</sup> positivity can be predict of better DFS and OS. Mean DFS was 70.1 months in p16<sup>INK4A</sup>-positive group and 59 months in p16<sup>INK4A</sup>-negative group ( $p:0.1$ ). Two, 3, and 5 year DFS rates were 83%, 77%, 71% in p16<sup>INK4A</sup>-positive group and 78%, 68%, 58% in p16<sup>INK4A</sup>-negative group. Also improved overall survival was found in p16<sup>INK4A</sup>-positive group. The median OS was 68.7 months in p16<sup>INK4A</sup>-positive group and 64.1 months in p16<sup>INK4A</sup>-negative group ( $p:0.2$ ). Two, 3 and 5-year values were; 77%, 70%, 63% in p16<sup>INK4A</sup>-positive group and 72%, 63%, 55% in p16<sup>INK4A</sup>-negative group. But these results did not reach to statistical significance. The Kaplan-Meier curves for DFS and OS, depending for p16<sup>INK4A</sup> is shown in Figure 2.

In the final Cox proportional hazard analysis with risk of disease-free survival as the end point, low nodal classification (N0-stage, hazard ratio [HR], 2.70; 95% CI, 1.57 to 4.67) and earlier TNM stage (HR, 2.16; 95% CI, 1.17 to 3.99) were found independent factors associated with good prognosis.

## Discussion

The potential role of HPV in carcinogenesis of head and neck cancers is studied in several trials and relatively high prevalence was found especially in oropharyngeal, floor of the mouth, oral cavity cancers and carcinoma of the tonsil (Brandsma et al., 1986; Brachman et al., 1992; Ogura et al., 1993; Noble-Topham et al., 1993; Brandwein et al., 1994; Gillison et al., 2000; Elongo et al., 2011; Huang et al., 2012; Ahmed et al., 2012; Rushatamukayanunt et al., 2014)

The correlation between p16<sup>INK4A</sup> and HPV in oral cavity and oropharyngeal cancers has been so close that p16<sup>INK4A</sup> considered to be not only a surrogate marker for HPV infection, but also a prognostic factor in SCCHN (Licitra et al., 2006; Smeets et al., 2007; Kumar et al., 2008; Fakhry et al., 2008; Lassen et al., 2009; Klussmann et al., 2009; Ahmed et al., 2012). Retrospective studies have signed improved outcomes in HPV associated SCCHN especially in oropharyngeal cancer (Lassen et al., 2009; Mantovani et al., 2001; Huang et al., 2012)

We analyzed correlation between the tumor p16<sup>INK4A</sup> expression and treatment response of patients with SCCHN except for oral cavity and oropharynx cancer.

In our knowledge this is the first study examine that p16<sup>INK4A</sup> can be prognostic marker of treatment response and survival in this subgroup of SCCHN patients like oral cavity and oropharynx cancers.

The etiologic role of HPV infection in laryngeal carcinoma is unclear. Although a correlation was determined with verrucous laryngeal carcinoma, a rare well-differentiated variant of squamous carcinoma with a low malignant potential, and HPV-6, HPV-11, or HPV-16 or related DNA (Brandsma et al., 1986; Noble-Topham et al., 1993; Fliss et al., 1994), the etiologic role of HPV is unclear because of the lack of more specific confirmatory methods for HPV detection and also viral DNA loads are rarely detected in laryngeal dysplasias and cell cultures derived from laryngeal cancers (Fouret et al., 1995; Poljak et al., 1997; Atula et al., 1999). In a one study, although a 2.4 fold increase in the risk of laryngeal cancer have found in HPV 16 positive patients, 14.4 fold increase have determined in the risk of orofaryngeal cancer (Mork et al., 2001).

Clayman et al. examined the association between HPV status and treatment outcomes in their laryngeal and hypopharyngeal carcinomas. Fifty-nine patient were with larynx cancer in this study. They were demonstrated that, %46 of all cohort were HPV-positive and HPV-positivity to be a negative prognostic indicator for survival (Clayman et al., 1994).

Wilson et al investigated the association between hypopharyngeal carcinoma and p16<sup>INK4A</sup> status. Twenty seven patients with hypopharyngeal carcinoma treated with radiochemotherapy (22 of 27 patients) or radiotherapy alone (5 of 27 patients) included in this study. They were found p16<sup>INK4A</sup>-positivity in 9 patients. There was no significant difference in OS, DFS and loco-regional control (LRC) between p16<sup>INK4A</sup>-positive or p16<sup>INK4A</sup>-negative groups. They were also demonstrated that p16<sup>INK4A</sup> was not a useful prognostic biomarker in hypopharyngeal cancers (Wilson et al., 2012).

Also there is lack of information regarding the prognostic significance of p16<sup>INK4A</sup> and HPV in nasopharynx carcinomas other than oral cavity and oropharynx cancers too.

In our trial, we examined the impact of p16<sup>INK4A</sup> expression on OS and DFS in 131 SCCHN patients out of oral cavity and oropharyngeal cancer. In our study the patients were especially in larynx cancer; 103 patients with larynx cancer. Improvement in DFS and OS were found in p16<sup>INK4A</sup>-positive group but the results did not show a statistical significance. Because the exception of oral cavity and oropharynx cancer and higher proportion of laryngeal patient numbers and Questionable relationship with HPV and the other site of SCCHN may be the reason of dissimilarity with current data on survival in our study.

In Gillison et al studies; they were compared HPV-positive with HPV-negative SCCHN, HPV-positive SCCHN patients tend to be more advanced stage (Gillison et al., 2000). In this study, we observed that p16<sup>INK4A</sup>-positive patients were associated with more advanced nodal stage (45% vs 37%), and more advanced TNM stage (64% vs 59%). The nodal stage and TNM stage associations, although shown in previous studies (Fakhry

C et al., 2008; Lassen et al., 2009) (4,8). In our study we were also found that p16<sup>INK4A</sup>- positive patients were associated with more female gender (18% vs 5%; p:0.01).

'The extent of primary lesion and neck disease are the major determinants of prognosis. The likelihood of local control is determined primarily by T-stage; there are conflicting data pertaining to a possible inverse relationship between N-stage and local control. The likelihood of locoregional control is impacted primarily by the overall AJCC stage, which accounts for both T- and N-stages, AJCC stage and N-stage are the major determinants of cause-specific survival' (Halperin et al., 2008) (28).

In our study TNM-stage and N-stage were the most important factors associated with improved DFS. Mean DFS was 72.6 months in N0 stage, 51.1 months in NI-III stage (p<0.001). Similarly mean DFS was 73.08 months in TNM stage I-II, 58.68 months in TNM stage III-IV (p:0.01). The results were suggested from literature.

The primary limitations of this study are retrospective approach and examining different primary tumor locations. In future, our study and other retrospective trials examining the role on survival of p16<sup>INK4A</sup> in SCCHN out of oral cavity and oropharynx cancers, may lead larger prospective randomized trials and the impact of p16<sup>INK4A</sup> on prognosis, risk stratification and staging should can be modified with these datas.

In conclusion, in contrast to oral cavity and oropharyngeal cancers, p16<sup>INK4A</sup>- positivity in patients with our study indicated improved OS and DFS but without statistical significance.

## Acknowledgements

The authors wish to thank Prof. Dr. M. Koc (Necmettin Erbakan University Meram Medical School, Head of Radiation Oncology Department) for continuous support.

## References

Ahmed HG, Mustafa S, Warille E (2012). Human papilloma virus attributable head and neck cancer in the Sudan assessed by p16<sup>INK4a</sup> immunostaining. *Asian Pac J Cancer Prev*, **13**, 6083-6.

Atula S, Grenman R, Kujari H, Syrjanen S (1999). Detection of human papillomavirus (HPV) in laryngeal carcinoma cell lines provides evidence for a heterogeneous cell population. *Eur J Cancer*, **35**, 825-32.

Brachman DG, Graves D, Vokes E, et al (1992). Occurrence of p53 gene deletions and human papilloma virus infection in human head and neck cancer. *Cancer Res*, **52**, 4832-6.

Brandsma JL, Steinberg BM, Abramson AL, et al (1986). Presence of human papillomavirus type 16 related sequences in verrucous carcinoma of the larynx. *Cancer Res*, **46**, 2185-8.

Brandwein M, Zeitlin J, Nuovo GJ, et al (1994). HPV detection using "hot start" polymerase chain reaction in patients with oral cancer. A clinicopathological study of 64 patients. *Mod Pathol*, **7**, 720-7.

Clayman GL, Stewart MG, Weber RS, et al (1994). Human papillomavirus in laryngeal and hypopharyngeal carcinomas: relationship to survival. *Arch Otolaryngol Head Neck Surg*, **120**, 743-8.

Dahlstrand H, Nasman A, Romanitan M, et al (2008). Human papillomavirus accounts both for increased incidence and better prognosis in tonsillar cancer. *Anticancer Res*, **28**, 1133-8.

Elongo KJ, Suresh A, Erode EM, et al (2011). Role of human papilloma virus in oral tongue squamous cell carcinoma. *Asian Pac J Cancer Prev*, **12**, 889-96.

Fakhry C, Westra WH, Li S, et al (2008). Improved survival of patients with human papillomavirus-positive head and neck squamous cell carcinoma in a prospective clinical trial. *J Natl Cancer Inst*, **100**, 261-9.

Fliss DM, Noble-Topham SE, McLachlin M, et al (1994). Laryngeal verrucous carcinoma. A clinicopathologic study and detection of human papillomavirus using polymerase chain reaction. *Laryngoscope*, **104**, 146-152.

Fourt P, Dabit D, Sibony M, et al (1995). Expression of p53 protein related to the presence of human papillomavirus infection in precancer lesions of the larynx. *Am J Pathol*, **146**, 599-604.

Gillison ML, Koch WM, Capone RB, et al (2000). Evidence for a causal association between human papillomavirus and subset of head and neck cancers. *J Natl Cancer Inst*, **92**, 709-20.

Halperin EC, Perez CA, Brady LW (2008). Principles and Practice of Radiation Oncology. Fifth edition 2008 by Lippincott Williams and Wilkins, a Wolters Kluwer Business, Philadelphia, PA 19106 USA.

Huang H, Zhang B, Chen W, et al (2012). Human papillomavirus infection and prognostic predictors in patients with oropharyngeal squamous cell carcinoma. *Asian Pac J Cancer Prev*, **13**, 891-6.

Kumar B, Cordell KG, Lee JS, et al (2008). EGFR, p16, HPV Titer, Bcl-xL and p53, sex, and smoking as indicators of response to therapy and survival in oropharyngeal cancer. *J Clin Oncol*, **26**, 3128-37.

Klussmann JP, Mooren JJ, Lehnen M, et al (2009). Genetic signatures of HPV-related and unrelated oropharyngeal carcinoma and their prognostic implications. *Clin Cancer Res*, **15**, 1779-86.

Lassen P, Eriksen JG, Hamilton-Dutoit S, et al (2009). Effect of HPV-associated p16<sup>INK4A</sup> expression on response to radiotherapy and survival in squamous cell carcinoma of the head and neck. *J Clin Oncol*, **27**, 1992-8.

Licitra L, Perrone F, Bossi P, et al (2006). High-risk human papillomavirus affects prognosis in patients with surgically treated oropharyngeal squamous cell carcinoma. *J Clin Oncol*, **24**, 5630-6.

Mantovani, L. Banks (2001). The human papillomavirus E6 protein and its contribution to malignant progression. *Oncogene*, **20**, 7874-87.

Mork J, Lie K, Glatte E, Hallmans G, et al (2001). Human papillomavirus infection as a risk factor for squamous-cell carcinoma of the head and neck. *N Engl J Med*, **344**, 1125-31.

Munger K, Basile JR, Duensing S, et al (2001). Biological activities and molecular targets of the human papillomavirus E7 oncoprotein. *Oncogene*, **20**, 7888-98.

Noble-Topham SE, Fliss DM, Hartwick WJ (1993). Detection and typing of human papillomavirus in verrucous carcinoma of the oral cavity using the polymerase chain reaction. *Arch Otolaryngol Head Neck Surg*, **119**, 1299-1302.

Ogura H, Watanabe S, Fukushima K, et al (1993). Human papillomavirus DNA in squamous cell carcinoma of the respiratory and upper digestive tracts. *Jpn J Clin Oncol*, **23**, 221-5.

Poljak M, Gale N, Kambic V (1997). Human papillomaviruses: a study of their prevalence in the epithelial hyperplastic lesions of the larynx. *Acta Otolaryngol Suppl*, **527**, 66-9.

Rushatamukayanunt P, Morita K, Matsukawa S, et al

- (2014). Lack of association between high-risk human papillomaviruses and oral squamous cell carcinoma in young Japanese patients. *Asian Pac J Cancer Prev*, **15**, 4135-41.
- Smeets SJ, Hesselink AT, Speel EJ, et al (2007). A novel algorithm for reliable detection of human papillomavirus in paraffin embedded head and neck cancer specimen, *Int J Cancer*, **121**, 2465-72.
- Wilson DD, Rahimi AS, Saylor DK et al (2012). p16 Not a Prognostic Marker for Hypopharyngeal Squamous Cell Carcinoma. *Arch Otolaryngol Head Neck Surg*, **138**, 556-61.
- Weinberger PM, Yu Z, Haffty BG, et al (2006). Molecular classification identifies a subset of human papillomavirus - associated oropharyngeal cancers with favorable prognosis. *J Clin Oncol*, **24**, 736-47.
- Villiers E, Weidauer E, Otto H, et (1985). Papillomavirus DNA in human tongue carcinomas. *Int J Cancer*, **36**.