RESEARCH ARTICLE

Editorial Process: Submission:04/06/2021 Acceptance:06/22/2021

Epidermal Growth Factor Receptor Gene Mutation Detection in Histology and Cytology Specimens of Primary Lung Adenocarcinoma: Immunohistochemistry Versus the Molecular Method

Nurul Shuhada Abdul Hamid, Anani Aila Mat Zin*

Abstract

Background: Epidermal growth factor receptor (EGFR) gene in lung adenocarcinoma is associated with good clinical response to EGFR-tyrosine kinase therapy. The two most common EGFR gene mutations, representing 80 to 90%, are the E746-A750 deletion in exon 19 and the L858R point mutation in exon 21. Materials and Methods: We have conducted the study to evaluate immunohistochemistry's performance in detecting the E746-A750 deletion in exon 19 of the EGFR gene in primary lung adenocarcinoma cases. This study examined 133 cases of primary lung adenocarcinoma for three years duration. The selected cases were tested for EGFR gene mutations by real-time PCR by a reference laboratory. Most cases (124) were diagnosed by tissue biopsy, though nine used cell block cytology. We performed an immunohistochemistry test on 75 cases that contained adequate diagnostic material in the paraffin block. Results: The test result was scored as 0 to 3+, based on the staining intensity and percentage of positive tumor cells. We evaluated the immunohistochemistry test's sensitivity and specificity compared to the EGFR gene mutations by real-time PCR. There was a significant association between gender, smoking status, and the EGFR gene mutations (P < 0.001). The overall sensitivity and specificity of the immunohistochemistry test were 40% and 100%, respectively. The positive predictive value and negative predictive values were 100% and 76.9%, each. Conclusions: The immunohistochemistry has high specificity but low sensitivity in the detection of E746-A750 deletion in exon 19 of the EGFR gene. The mutation-specific antibody used in this study was unable to detect other uncommon variants of exon 19 deletions. With high specificity value, immunohistochemistry may provide an adjunct to molecular testing for detecting the most common EGFR gene mutations in cases of a low cellularity sample, financially-limited situations, or in critically ill cases where urgent targeted therapy is needed.

Keywords: Epidermal growth factor receptor- E746-A750 deletion- immunohistochemistry- lung adenocarcinoma

Asian Pac J Cancer Prev, 22 (6), 1935-1942

Introduction

Lung cancer remains the most common cancer worldwide, with an estimated 2.09 million cases reported in the year 2018, and is also associated with the highest cancer-related deaths (Torre et al., 2012; Bray et al., 2018). Based on the national data, lung cancer is the second most common cancer in males and the fifth most common cancer in females. The peak age of diagnosis is 70 and above, and more frequently encountered among Malay populations. At diagnosis, most cases are inoperable, locally advanced, or metastatic disease (Azizah et al., 2016). According to the Malaysian study on cancer survival, 3,007 cases of stage IV lung cancer were diagnosed from 2007 to 2011, with a five-year survival of only 6.3 % (Azizah Noor Hashimah et al., 2018). Lung cancer diagnosis requires a combination of clinical evaluation, radiology, and pathological findings. Recent studies have shown that the incidence of lung adenocarcinoma is increasing, but squamous cell carcinoma is decreasing (Alberg et al., 2013; Liam et al., 2006). There are several driver gene mutations in lung carcinoma pathogenesis, including EGFR, KRAS, BRAF, HER2, AKT1, NRAS, PIK3CA, MEK1, EML4-ALK, and MET amplification. The most relevant mutations in clinical practice are EGFR gene mutations and ALK rearrangements. These two mutations are usually seen in many tumour especially lung adenocarcinoma, and there are specific targeted therapies available (Lindeman et al., 2018; Tsao et al., 2006). Epidermal growth factor receptor (EGFR) mutations are observed in a big proportion of patients with non-small cell lung cancer (NSCLC) from Asian populations (Lee et al., 2021). Overexpression

Pathology Department, School of Medical Sciences, Universiti Sains Malaysia, Kota Bharu, Kelantan, Malaysia. *For Correspondence: ailakb@usm.my

Nurul Shuhada Abdul Hamid and Anani Aila Mat Zin

of EGFR is also seen in gallbladder carcinoma which suggesting that altered expression of these genes maybe a possible mechanism in carcinogenesis (Abee et al., 2021). Based on the Izadian et al., (2017), CDH1 and EGFRbiomarkers increased in the black lesions (anthracosis) of lung tissue. According to the latest guidelines by the American College of Pathologists (2018), reflex molecular testing of EGFR gene mutations by next-generation sequencing method should be performed in all cases of primary lung cancer with adenocarcinoma component (Lindeman et al., 2018).

Although molecular testing is the gold standard for detecting EGFR gene mutations, the facilities are not readily available in most pathology laboratories in Malaysia. Molecular testing is expensive, complicated, and requires specialized personnel to operate and interpret the test. Guidelines recommended first-line (1L) treatment of EGFR mutations advanced NSCLC with first- or second-generation (1G/2G) EGFR-tyrosine kinase inhibitors (TKIs) erlotinib, gefitinib or afatinib (Lee et al., 2021). Because of the importance of identifying the EFGR gene mutation, particularly in lung adenocarcinoma, we conducted this study to evaluate immunohistochemistry's performance in detecting the specific EGFR mutated protein. Immunohistochemistry is a well-established test and routinely performed in all anatomical pathology laboratories. It is a rapid one-day process and cheaper compared to molecular testing. The test can be performed in a case where limited diagnostic material available such as cell block cytology, in which the tumor concentration may be below the sensitivity level detected by a molecular test (Chabot-Richards et al., 2015). Also, most pathologists are familiar with immunohistochemistry and can interpret the result without difficulty. The aim of this study was to evaluate immunohistochemistry's performance in detecting the E746-A750 deletion in exon 19 of the EGFR gene in primary lung adenocarcinoma cases.

Materials and Methods

Case and sample selection

This cross-sectional study was carried out at Hospital Raja Perempuan Zainab II, Kota Bharu, for 42 months from January 2014 to June 2017, including 133 cases. The selected cases were primary lung adenocarcinoma, diagnosed based on tissue biopsy (histology) or cytology samples. In this study, we further categorized the histologic diagnosis into NSCC favor adenocarcinoma, NSCC NOS, favor adenosquamous carcinoma, and NSCC NOS according to the recent 2015 WHO classification of a lung tumor in small biopsy and cytology samples. Clinical and pathologic data were obtained by reviewing medical and pathology reports. Tumor staging was based on the clinical stage because there was no resected specimen available upon diagnosis. All 133 cases were tested for the EGFR gene mutations by real-time polymerase chain reaction (real-time PCR) by a reference laboratory. We found 75 cases from tissue biopsy and cell block cytology with sufficient material for the immunohistochemistry test. The sample size was calculated by using the estimation of sensitivity and specificity using sample size calculator

version 1.7 from Unit Biostatistics and Research Methodology, Universiti Sains Malaysia.

Immunohistochemistry procedures

According to the standard laboratory protocol and manufacturer guidelines, we performed the immunohistochemistry test using a semi-automated method. The immunohistochemistry used was a mutation-specific rabbit monoclonal antibody, clone SP111, to detect detection of E746-A750 deletion in exon 19 of the EGFR gene. Briefly, 3 to 4-micron thick sections of tissue were transferred to poly-1-lysine precoated slides. After placed on a hot plate at 60°C for 1 hour, the slides were rehydrated with two changes of xylene for 5 minutes each, followed by immersion in two changes of absolute alcohol (100%) for 2 minutes each. The slides were immersed into four different descending concentrations of alcohol for 2 minutes each, subsequently in distilled water for 2 minutes. Heat-induced epitope retrieval was applied for antigen retrieval by using the pressure cooker method. The slides were incubated in antigen retrieval buffer (Tris/EDTA pH 9.0, sodium citrate pH 6.0) within a fully pressurized pressure cooker for 3 minutes, followed by the process of cooling down in cold running water for 10 minutes. The application of peroxidase blocking agent was using Squenza Immunostainer, incubated for 5 minutes, and followed by a brief washed in distilled water. The primary antibody dilution was 1: 100, incubated overnight at 4°C, followed by washing in Tris-buffered tween solution (Kitamura A, Hosoda W, Sasaki E, Mitsudomi T, Yatabe Y et al., 2010). The slides were then incubated in 3,3'-diaminobenzidine for 5 minutes and washed with distilled water, followed by counterstaining with Harris Hematoxylin for 5 seconds, dehydration, and coverslipped using Cytoseal XYL mounting medium.

Immunohistochemistry scoring

The immunohistochemistry scoring was modified according to the previous literature (Seo et al., 2014; Hitij et al., 2017; Brevet et al., 2010). The evaluation was performed under high power magnification (400x). The scores were based on the staining intensity of cytoplasmic and/or membranous distribution and percentage of positive tumor cells, as listed below:

 \bullet Score 0: No staining or weak staining, in <10 % of tumor cells

- Score 1+: Weak staining, in $\geq 10\%$ of tumor cells
- Score 2+: Moderate staining, in \geq 10% of tumor cells
- Score 3+: Strong staining, in ≥ 10 % of tumor cells

Scores of 1 and above were considered a positive result (Hitij NT, Kern I, Sadikov A, et al., 2017); Brevet M, Arcila M, Ladanyi M. et al., 2010). The test evaluation was performed by a senior pathologist, who was blinded to the clinical history and the *EGFR* gene mutations result by real-time PCR.

EGFR gene mutations by real-time PCR

Data for *EGFR* gene mutations result of exon 18 to 21 by real-time PCR performed by a reference laboratory (Subang Jaya Medical Center) were retrieved from the Department of Pathology, Hospital Raja Perempuan

Statistical analysis

Descriptive statistics were used to describe the clinicopathological data. The association between clinicopathological data and the *EGFR* gene mutations was calculated using the Pearson Chi-Square test or Fisher's exact test when appropriate. A p-value of <0.05 indicated statistical significance. The sensitivity and specificity of the immunohistochemistry test compared to the real-time PCR were calculated. All statistical analyses were conducted using Statistical Package for Social Sciences (SPSS) program version 24.

Results

Clinicopathological data

Table 1 summarizes the clinicopathological data of the selected cases. The 133 cases consisted of 73 males (54.9%) and 60 females (45.1%), with a mean age of 59.5. Malay ethnicity is predominant, 123 cases (92.5%), followed by Chinese, 9 cases (6.8%), and 1 Siamese (0.8%). There were 66 patients (49.6%) who were never smokers, while 12 (9.0%) were smokers. Ex-smokers accounted for 47 cases (35.3%). Smoking history was not available in 8 cases (6.0%). The clinical staging was assigned according to the 8th edition of the American Joint Committee on Cancer TNM classification. By the TNM stage, the majority, 128 cases (96.2%) were diagnosed at stage IV with only 5 cases (3.8%) at stage III, with none diagnosed as Stage I or II. We diagnosed 124 cases (93.2%) based on the tissue biopsy, with the cytological diagnosis of 9 cases (6.8%). NSCC, favor adenocarcinoma was predominant, 124 cases (93.2%), followed by NSCC, NOS of 4 cases (3.0%), and 5 cases (3.8%) of NSCC, NOS possible adenosquamous carcinoma. EGFR gene mutations were present in 59 cases (44.4%) and absent in 74 cases (55.6%). Exon 19 deletion was detected in the majority of cases involving 44 cases (33.1%), followed by exon 21 mutation in 13 cases (9.8%), with only one each (0.8%) for exon 18 and exon 20 mutations. Two cases (1.5%) with exon 19 deletion on the initial biopsy

developed disease progression following tyrosine kinase therapy, and a repeat molecular testing showed acquired T790M mutation, which was not detected before treatment given.

Association between clinicopathological data and the EGFR gene mutations by real-time PCR

Table 2 presents the association between the clinicopathological data and the EGFR gene mutations. There was a statistically significant association between gender and EGFR gene mutations. Mutations occurred more frequently in females than males (73.3% versus 20.5%, P < 0.001). There was no significant association between mean age and the detection of the EGFR gene mutations (P = 0.599). There were higher mutation rates among Malay (44.7%) than Chinese (44.4%), and there was no mutation in one Siamese case. However, the difference was not statistically significant (P > 0.950). There was no significant association between clinical staging and the EGFR gene mutations. We further analyzed cases with known smoking status. The EGFR gene mutations were more common in never-smoker's cases (69.7%) than in ever-smokers (15.3%).

The association was statistically significant, with P < 0.001 (Table 3). Most female (56 cases, 96.6%) were never smokers, while the majority of the males were either ex-smoker or current smoker (57 cases, 85.1%). There was no significant association between each type of exon mutation with smoking history, with P > 0.05 (Table 4).

Immunohistochemistry results

An immunohistochemistry test was performed in 75 cases (56.4%). The remaining 58 cases (43.6%) had exhausted tissue in the paraffin block, thus unable to proceed with the test.

Total of 65 cases (48.9%) showed no immunohistochemistry expression (score 0). Ten cases were positive for immunohistochemistry, with a score of 1+ (4 cases), 2+ (4 cases), and 3+ (2 cases). Out of 65 cases with a score of 0 on immunohistochemistry, 49 cases had negative *EGF*R gene mutations by real-time PCR. One case with exon 21 mutation detected by real-time

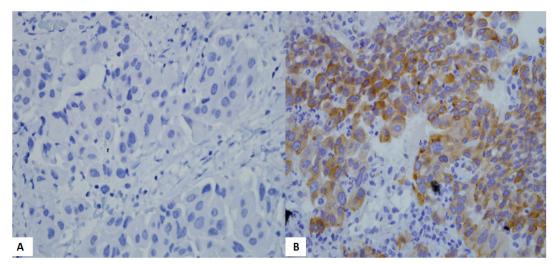

Figure 1. Immunohistochemistry Test for the E746-A750 Deletion in Exon 19 of the EGFR Gene. (A) negative control (x400 magnification), (B) positive control (x400 magnification).

Nurul Shuhada Abdul Hamid and Anani Aila Mat Zin

Table 1. Clinicopathological Data and the EGFR Gene Mutations by Real-Time PCR (number = 133)

Sex 73 (54.9) Female 60 (45.1) Age 59.52 (11.01) Ethnicity Malay 123(92.5) Chinese 9 (6.8) Others 1 (0.8) Smoking Status Smoker Smoker 12 (9.0) Never-smoker 66 (49.6) Ex-smoker 47 (35.3) Not available 8 (6.0) Clinical Staging Stage I Stage I 0 (0.0) Stage II 0 (0.0) Stage II 0 (0.0) Stage II 0 (0.0) Stage IV 128 (96.2) Type of Specimen Biopsy/Histology Biopsy/Histology 124 (93.2) Cytology 9 (6.8) Histological Diagnosis NSCC, NOS NSCC, NOS 4 (3.0) NSCC, NOS 4 (3.0) NSCC, NOS possible 5 (3.8) adenosquamous EGFR mutation analysis Wild-type (negative) 74 (55.6) Exon 18 1 (0.8)	Variables	number (%)
Female 60 (45.1) Age 59.52 (11.01) Ethnicity Malay 123(92.5) Chinese 9 (6.8) Others 1 (0.8) Smoking Status Smoker Smoker 12 (9.0) Never-smoker 66 (49.6) Ex-smoker 47 (35.3) Not available 8 (6.0) Clinical Staging 2 Stage I 0 (0.0) Stage II 0 (0.0) Stage II 0 (0.0) Stage IV 128 (96.2) Type of Specimen Biopsy/Histology Biopsy/Histology 124(93.2) Cytology 9 (6.8) Histological Diagnosis NSCC, NOS NSCC, NOS possible 5 (3.8) adenosquamous EGFR mutation analysis Wild-type (negative) 74 (55.6) Exon 18 1 (0.8) Exon 19 44 (33.1) Exon 20 1 (0.8) Exon 21 13 (9.8) Acquired T790M mutation after 2 (1.5) <	Sex	
Age 59.52 (11.01) Ethnicity 123(92.5) Chinese 9 (6.8) Others 1 (0.8) Smoking Status 12 (9.0) Never-smoker 66 (49.6) Ex-smoker 47 (35.3) Not available 8 (6.0) Clinical Staging 3 Stage I 0 (0.0) Stage II 0 (0.0) Stage IV 128 (96.2) Type of Specimen Biopsy/Histology Biopsy/Histology 124(93.2) Cytology 9 (6.8) Histological Diagnosis NSCC, NOS NSCC, NOS possible 5 (3.8) adenosquamous 5 (3.8) EGFR mutation analysis 1 (0.8) Exon 18 1 (0.8) Exon 19 44 (33.1) Exon 20 1 (0.8) Exon 21 13 (9.8) Acqu	Male	73 (54.9)
Ethnicity Malay 123(92.5) Chinese 9 (6.8) Others 1 (0.8) Smoking Status Smoker Smoker 12 (9.0) Never-smoker 66 (49.6) Ex-smoker 47 (35.3) Not available 8 (6.0) Clinical Staging U Stage I 0 (0.0) Stage II 0 (0.0) Stage III 0 (0.0) Stage IV 128 (96.2) Type of Specimen Biopsy/Histology Biopsy/Histology 124(93.2) Cytology 9 (6.8) Histological Diagnosis NSCC, favor ADC NSCC, favor ADC 124 (93.2) NSCC, NOS 4 (3.0) NSCC, NOS 4 (3.0) NSCC, NOS possible 5 (3.8) adenosquamous EGFR mutation analysis Wild-type (negative) 74 (55.6) Exon 18 1 (0.8) Exon 20 1 (0.8) Exon 21 13 (9.8) Acquired T790M mutation after 2 (1.5)	Female	60 (45.1)
Malay 123(92.5) Chinese 9 (6.8) Others 1 (0.8) Smoking Status 12 (9.0) Never-smoker 66 (49.6) Ex-smoker 47 (35.3) Not available 8 (6.0) Clinical Staging 8 (6.0) Clinical Staging 0 (0.0) Stage I 0 (0.0) Stage II 0 (0.0) Stage IV 128 (96.2) Type of Specimen 124 (93.2) Cytology 9 (6.8) Histological Diagnosis 124 (93.2) NSCC, favor ADC 124 (93.2) NSCC, favor ADC 124 (93.2) NSCC, NOS 4 (3.0) NSCC, NOS 4 (3.0) NSCC, NOS possible 5 (3.8) adenosquamous 5 EGFR mutation analysis 1 (0.8) Exon 18 1 (0.8) Exon 19 44 (33.1) Exon 20 1 (0.8) Exon 21 13 (9.8) Acquired T790M mutation after 2 (1.5)	Age	59.52 (11.01)
Chinese 9 (6.8) Others 1 (0.8) Smoking Status 12 (9.0) Never-smoker 66 (49.6) Ex-smoker 47 (35.3) Not available 8 (6.0) Clinical Staging 0 (0.0) Stage I 0 (0.0) Stage II 0 (0.0) Stage III 5 (3.8) Stage IV 128 (96.2) Type of Specimen 124 (93.2) Cytology 9 (6.8) Histological Diagnosis NSCC, favor ADC NSCC, NOS 4 (3.0) NSCC, NOS possible 5 (3.8) adenosquamous 5 (3.8) EGFR mutation analysis 1 (0.8) Wild-type (negative) 74 (55.6) Exon 18 1 (0.8) Exon 19 44 (33.1) Exon 20 1 (0.8) Exon 21 13 (9.8) Acquired T790M mutation after 2 (1.5)	Ethnicity	
Others 1 (0.8) Smoking Status 12 (9.0) Never-smoker 66 (49.6) Ex-smoker 47 (35.3) Not available 8 (6.0) Clinical Staging 8 (6.0) Clinical Staging 0 (0.0) Stage I 0 (0.0) Stage II 0 (0.0) Stage III 5 (3.8) Stage IV 128 (96.2) Type of Specimen 124(93.2) Cytology 9 (6.8) Histological Diagnosis 124 (93.2) NSCC, favor ADC 124 (93.2) NSCC, NOS 4 (3.0) NSCC, NOS possible 5 (3.8) adenosquamous 5 (3.8) EGFR mutation analysis 1 (0.8) Wild-type (negative) 74 (55.6) Exon 18 1 (0.8) Exon 19 44 (33.1) Exon 19 44 (33.1) Exon 20 1 (0.8) Exon 21 13 (9.8) Acquired T790M mutation after 2 (1.5)	Malay	123(92.5)
Smoking Status 12 (9.0) Never-smoker 66 (49.6) Ex-smoker 47 (35.3) Not available 8 (6.0) Clinical Staging 8 (6.0) Clinical Staging 0 (0.0) Stage I 0 (0.0) Stage II 0 (0.0) Stage II 0 (0.0) Stage IV 128 (96.2) Type of Specimen 124 (93.2) Cytology 9 (6.8) Histological Diagnosis V NSCC, favor ADC 124 (93.2) NSCC, NOS 4 (3.0) NSCC, NOS possible 5 (3.8) adenosquamous EGFR mutation analysis Wild-type (negative) 74 (55.6) Exon 18 1 (0.8) Exon 19 44 (33.1) Exon 19 44 (33.1) Exon 20 1 (0.8) Exon 21 13 (9.8) Acquired T790M mutation after 2 (1.5)	Chinese	9 (6.8)
Smoker 12 (9.0) Never-smoker 66 (49.6) Ex-smoker 47 (35.3) Not available 8 (6.0) Clinical Staging 8 (6.0) Stage I 0 (0.0) Stage II 0 (0.0) Stage II 0 (0.0) Stage II 5 (3.8) Stage IV 128 (96.2) Type of Specimen 124 (93.2) Cytology 9 (6.8) Histological Diagnosis 124 (93.2) NSCC, favor ADC 124 (93.2) NSCC, NOS 4 (3.0) NSCC, NOS possible 5 (3.8) adenosquamous 5 (3.8) EGFR mutation analysis 74 (55.6) Exon 18 1 (0.8) Exon 19 44 (33.1) Exon 20 1 (0.8) Exon 21 13 (9.8) Acquired T790M mutation after 10 (5.5)	Others	1 (0.8)
Never-smoker 66 (49.6) Ex-smoker 47 (35.3) Not available 8 (6.0) Clinical Staging 8 (6.0) Stage I 0 (0.0) Stage II 0 (0.0) Stage II 0 (0.0) Stage II 0 (0.0) Stage II 5 (3.8) Stage IV 128 (96.2) Type of Specimen 124 (93.2) Cytology 9 (6.8) Histological Diagnosis 124 (93.2) NSCC, favor ADC 124 (93.2) NSCC, NOS 4 (3.0) NSCC, NOS possible 5 (3.8) adenosquamous EGFR mutation analysis Wild-type (negative) 74 (55.6) Exon 18 1 (0.8) Exon 19 44 (33.1) Exon 20 1 (0.8) Exon 21 13 (9.8) Acquired T790M mutation after 2 (1.5)	Smoking Status	
Ex-smoker 47 (35.3) Not available 8 (6.0) Clinical Staging 0 (0.0) Stage I 0 (0.0) Stage II 0 (0.0) Stage III 5 (3.8) Stage IV 128 (96.2) Type of Specimen 124 (93.2) Cytology 9 (6.8) Histological Diagnosis 124 (93.2) NSCC, favor ADC 124 (93.2) NSCC, NOS 4 (3.0) NSCC, NOS possible 5 (3.8) adenosquamous 5 (3.8) EGFR mutation analysis 1 (0.8) Exon 18 1 (0.8) Exon 19 44 (33.1) Exon 20 1 (0.8) Exon 21 13 (9.8) Acquired T790M mutation after 2 (1.5)	Smoker	12 (9.0)
Not available 8 (6.0) Clinical Staging 0 (0.0) Stage I 0 (0.0) Stage II 0 (0.0) Stage II 0 (0.0) Stage III 5 (3.8) Stage IV 128 (96.2) Type of Specimen 124 (93.2) Cytology 9 (6.8) Histological Diagnosis V NSCC, favor ADC 124 (93.2) NSCC, NOS 4 (3.0) NSCC, NOS 4 (3.0) NSCC, NOS possible 5 (3.8) adenosquamous EGFR mutation analysis Wild-type (negative) 74 (55.6) Exon 18 1 (0.8) Exon 19 44 (33.1) Exon 20 1 (0.8) Exon 21 13 (9.8) Acquired T790M mutation after 2 (1.5)	Never-smoker	66 (49.6)
Clinical Staging Stage I 0 (0.0) Stage II 0 (0.0) Stage III 5 (3.8) Stage IV 128 (96.2) Type of Specimen 124 (93.2) Cytology 9 (6.8) Histological Diagnosis 124 (93.2) NSCC, favor ADC 124 (93.2) NSCC, NOS 4 (3.0) NSCC, NOS possible 5 (3.8) adenosquamous 5 (3.8) EGFR mutation analysis 1 (0.8) Exon 18 1 (0.8) Exon 19 44 (33.1) Exon 20 1 (0.8) Exon 21 13 (9.8) Acquired T790M mutation after 2 (1.5)	Ex-smoker	47 (35.3)
Stage I 0 (0.0) Stage II 0 (0.0) Stage III 5 (3.8) Stage IV 128 (96.2) Type of Specimen 124(93.2) Cytology 9 (6.8) Histological Diagnosis 124 (93.2) NSCC, favor ADC 124 (93.2) NSCC, favor ADC 124 (93.2) NSCC, NOS 4 (3.0) NSCC, NOS possible 5 (3.8) adenosquamous 5 (3.8) EGFR mutation analysis Yild-type (negative) Wild-type (negative) 74 (55.6) Exon 18 1 (0.8) Exon 20 1 (0.8) Exon 21 13 (9.8) Acquired T790M mutation after 2 (1.5)	Not available	8 (6.0)
Stage II 0 (0.0) Stage III 5 (3.8) Stage IV 128 (96.2) Type of Specimen 124 (93.2) Biopsy/Histology 9 (6.8) Histological Diagnosis 9 (6.8) NSCC, favor ADC 124 (93.2) NSCC, NOS 4 (3.0) NSCC, NOS possible 5 (3.8) adenosquamous 5 (3.8) EGFR mutation analysis 1 (0.8) Exon 18 1 (0.8) Exon 19 44 (33.1) Exon 20 1 (0.8) Exon 21 13 (9.8) Acquired T790M mutation after 2 (1.5)	Clinical Staging	
Stage III 5 (3.8) Stage IV 128 (96.2) Type of Specimen 124(93.2) Biopsy/Histology 9 (6.8) Histological Diagnosis 124 (93.2) NSCC, favor ADC 124 (93.2) NSCC, NOS 4 (3.0) NSCC, NOS possible 5 (3.8) adenosquamous 5 (3.8) EGFR mutation analysis 74 (55.6) Exon 18 1 (0.8) Exon 19 44 (33.1) Exon 20 1 (0.8) Exon 21 13 (9.8) Acquired T790M mutation after 2 (1.5)	Stage I	0 (0.0)
Stage IV 128 (96.2) Type of Specimen 124(93.2) Biopsy/Histology 9 (6.8) Histological Diagnosis 9 (6.8) NSCC, favor ADC 124 (93.2) NSCC, NOS 4 (3.0) NSCC, NOS possible 5 (3.8) adenosquamous 5 (3.8) EGFR mutation analysis 1 (0.8) Exon 18 1 (0.8) Exon 19 44 (33.1) Exon 20 1 (0.8) Exon 21 13 (9.8) Acquired T790M mutation after 2 (1.5)	Stage II	0 (0.0)
Type of SpecimenBiopsy/Histology124(93.2)Cytology9 (6.8)Histological Diagnosis9 (6.8)NSCC, favor ADC124 (93.2)NSCC, NOS4 (3.0)NSCC, NOS possible5 (3.8)adenosquamous5 (3.8)EGFR mutation analysis74 (55.6)Exon 181 (0.8)Exon 1944 (33.1)Exon 201 (0.8)Exon 2113 (9.8)Acquired T790M mutation after2 (1.5)	Stage III	5 (3.8)
Biopsy/Histology124(93.2)Cytology9 (6.8)Histological Diagnosis124 (93.2)NSCC, favor ADC124 (93.2)NSCC, NOS4 (3.0)NSCC, NOS possible5 (3.8)adenosquamous5 (3.8)EGFR mutation analysis74 (55.6)Exon 181 (0.8)Exon 1944 (33.1)Exon 201 (0.8)Exon 2113 (9.8)Acquired T790M mutation after treatment2 (1.5)	Stage IV	128 (96.2)
Cytology9 (6.8)Histological Diagnosis124 (93.2)NSCC, favor ADC124 (93.2)NSCC, NOS4 (3.0)NSCC, NOS possible5 (3.8)adenosquamous5 (3.8)EGFR mutation analysis74 (55.6)Exon 181 (0.8)Exon 1944 (33.1)Exon 201 (0.8)Exon 2113 (9.8)Acquired T790M mutation after treatment2 (1.5)	Type of Specimen	
Histological Diagnosis NSCC, favor ADC NSCC, NOS NSCC, NOS adenosquamous EGFR mutation analysis Wild-type (negative) Exon 18 Exon 19 Exon 19 Exon 20 Exon 21 Acquired T790M mutation after treatment 2 (1.5)	Biopsy/Histology	124(93.2)
NSCC, favor ADC 124 (93.2) NSCC, NOS 4 (3.0) NSCC, NOS possible 5 (3.8) adenosquamous 5 (3.8) EGFR mutation analysis 74 (55.6) Exon 18 1 (0.8) Exon 19 44 (33.1) Exon 20 1 (0.8) Exon 21 13 (9.8) Acquired T790M mutation after 2 (1.5)	Cytology	9 (6.8)
NSCC, NOS4 (3.0)NSCC, NOS possible5 (3.8)adenosquamous5 (3.8)EGFR mutation analysis74 (55.6)Exon 181 (0.8)Exon 1944 (33.1)Exon 201 (0.8)Exon 2113 (9.8)Acquired T790M mutation after treatment2 (1.5)	Histological Diagnosis	
NSCC, NOS possible5 (3.8)adenosquamousEGFR mutation analysisWild-type (negative)74 (55.6)Exon 181 (0.8)Exon 1944 (33.1)Exon 201 (0.8)Exon 2113 (9.8)Acquired T790M mutation after treatment2 (1.5)	NSCC, favor ADC	124 (93.2)
adenosquamousEGFR mutation analysisWild-type (negative)74 (55.6)Exon 181 (0.8)Exon 1944 (33.1)Exon 201 (0.8)Exon 2113 (9.8)Acquired T790M mutation after treatment2 (1.5)	NSCC, NOS	4 (3.0)
EGFR mutation analysis Wild-type (negative) 74 (55.6) Exon 18 1 (0.8) Exon 19 44 (33.1) Exon 20 1 (0.8) Exon 21 13 (9.8) Acquired T790M mutation after 2 (1.5)	NSCC, NOS possible	5 (3.8)
Wild-type (negative) 74 (55.6) Exon 18 1 (0.8) Exon 19 44 (33.1) Exon 20 1 (0.8) Exon 21 13 (9.8) Acquired T790M mutation after 2 (1.5)	adenosquamous	
Exon 18 1 (0.8) Exon 19 44 (33.1) Exon 20 1 (0.8) Exon 21 13 (9.8) Acquired T790M mutation after 2 (1.5)	EGFR mutation analysis	
Exon 19 44 (33.1) Exon 20 1 (0.8) Exon 21 13 (9.8) Acquired T790M mutation after 12 (1.5)	Wild-type (negative)	74 (55.6)
Exon 20 1 (0.8) Exon 21 13 (9.8) Acquired T790M mutation after 2 (1.5)	Exon 18	1 (0.8)
Exon 21 13 (9.8) Acquired T790M mutation after treatment 2 (1.5)	Exon 19	44 (33.1)
Acquired T790M mutation after treatment 2 (1.5)	Exon 20	1 (0.8)
treatment 2 (1.5)	Exon 21	13 (9.8)
	Acquired T790M mutation after	
EGER Enidermal Growth Factor Recentor: PCR Polymerase Cha		

EGFR, Epidermal Growth Factor Receptor; PCR, Polymerase Chain Reaction.

PCR also showed a score of 0 on immunohistochemistry. However, in the remaining 15 cases, exon 19 deletion was detected by real-time PCR. Ten cases with positive immunohistochemistry tests were confirmed to have exon 19 deletions of the *EGFR* gene by the real-time PCR (Table 5). Figure 1 showed immunohistochemistry results according to each score.

Sensitivity and specificity of the immunohistochemistry expression

The sensitivity, specificity, PPV, and NPV were calculated and presented in Table 6. Score 1 and above were considered positive. The immunohistochemistry showed excellent specificity results (100%), with no

Table 2.	Associa	tion be	etween Clir	nicoj	oathological	Data
and the	EGFR	Gene	Mutations	by	Real-Time	PCR
(n = 133))					

EF	GR gene mut	ation statu	IS
Negative	Positive	number	p-value
number (%)	number (%)		
			<0.001ª
58 (79.5)	15 (20.5)	73	
16 (26.7)	44 (73.3)	60	
			0.599ª
38 (53.5)	33 (46.5)	71	
36 (58.1)	26 (41.9)	62	
			>0.950 ^b
68 (55.3)	55 (44.7)	123	
5 (55.6)	4 (44.4)	9	
1 (100.0)	0 (0.0)	1	
			0.382 ^b
4 (80.0)	1 (20.0)	5	
70 (54.7)	58 (45.3)	128	
	Negative number (%) 58 (79.5) 16 (26.7) 38 (53.5) 36 (58.1) 68 (55.3) 5 (55.6) 1 (100.0) 4 (80.0)	Negative number (%) Positive number (%) 58 (79.5) 15 (20.5) 16 (26.7) 44 (73.3) 38 (53.5) 33 (46.5) 36 (58.1) 26 (41.9) 68 (55.3) 55 (44.7) 5 (55.6) 4 (44.4) 1 (100.0) 0 (0.0) 4 (80.0) 1 (20.0)	number (%) number (%) 58 (79.5) 15 (20.5) 73 16 (26.7) 44 (73.3) 60 38 (53.5) 33 (46.5) 71 36 (58.1) 26 (41.9) 62 68 (55.3) 55 (44.7) 123 5 (55.6) 4 (44.4) 9 1 (100.0) 0 (0.0) 1 4 (80.0) 1 (20.0) 5

^aChi-Square test, bFisher's Exact test; EGFR, Epidermal Growth Factor Receptor; PCR, Polymerase Chain Reaction

Table 3. Association between Smoking Status and the EGFR Gene Mutations (number = 125)

Variables	EFGR gene mutation status		number	P-value (Chi-square)
	Negative number (%)	Positive number (%)		
Smoking status				< 0.001
Ever-smokers	50 (84.7)	9 (15.3)	59	
Never-smokers	20 (30.3)	46 (69.7)	66	

EGFR, Epidermal Growth Factor Receptor

false-positive results detected compared to real-time PCR. However, the test had low sensitivity (40%). There were fifteen cases of false-negative immunohistochemistry, which contributed to the low sensitivity result. The PPV was excellent (100%), indicates that in a case where the immunohistochemistry test was positive, there is a high probability that the patients harbor *EGFR* gene mutations. The NPV was fair, 76.9%. In cases with negative immunohistochemistry results, a confirmatory *EGFR* gene mutation by a molecular method is strongly indicated.

Table 4. Association between Specific Exon Mutations of the EGFR Gene and Smoking Status (number = 55)

Variables	Smoking status		number	aP-value
	Ever-smoker	Never-smoker		
	number (%)	number (%)		
Exon				
18	0 (0.0)	1 (100.0)	1	1
19	8 (19.5)	33 (80.5)	41	0.421
20	0 (0.0)	1 (100.0)	1	1
21	1 (8.3)	11(91.7)	12	0.666

^a, Fisher's Exact test; EGFR, Epidermal Growth Factor Receptor

Table 5. Immunohistochemistry of EGFR Expression in Comparison with the Real-Time PCR Method (Number = 75)

	Immunohistochemistry expression (score / number)	Real-time PCR analysis (number)
Exon 18	-	-
Exon 19	Score 0 (15)	25
	Score 1+ (4)	
	Score 2+ (4)	
	Score 3+ (2)	
Exon 20	-	-
Exon 21	Score 0 (1)	1
Wild type	Score 0 (49)	49

EGFR, Epidermal Growth Factor Receptor; PCR, Polymerase Chain Reaction

Discussion

Lung cancer is the third most common cancer in Malaysia, based on the National Cancer Registry (NCR) published in 2016. According to the national statistics, for males, lung cancer is the second most common cancer accounted for 7,415 cases, and the fifth most common cancer in the female with 3,193 cases reported in 5 years (Azizah et al., 2016). In our study, there was no significant gender difference between the number of cases reported (73 males and 60 females). The majority of the Kelantan population are Malay, thus explained the highest frequency of lung adenocarcinoma among Malay ethnicity in this study. Smoking-related lung carcinoma was well-described in the literature (Liam et al., 2006). Interestingly, based on our data, almost half of lung adenocarcinoma cases with EGFR gene mutations were female with no tobacco exposure. Sun et al., (2007) defined a never-smoker as an

DOI:10.31557/APJCP.2021.22.6.1935 Epidermal Growth Factor Receptor Gene Mutation Detection

Table 6. Sensitivity,	Specificity, PF	PV, and NPV of		
Immunohistochemistry Test in the Detection of the				
EGFR Gene Mutations				
	Percentage	95% CI		
Sensitivity	40	34.3-45.6%		

Sensitivity	40	34.3-45.6%
Specificity	100	99.0-100.0%
Positive predictive value	100	99.0- 100.0%
Negative predictive value	76.9	72.0- 81.8%

Abbreviations: PPV, positive predictive value; PPV, number of positive; cases / number of cases with positive screening results \times 100,000; NPV, negative predictive value; NPV, number of negative; cases / number of cases with positive screening results \times 100,000

individual who has had less than 100 cigarette exposure in a lifetime. Lung cancer in never-smokers has distinct epidemiological data, clinical manifestations, and histological subtype (Yang et al., 2011). Our findings are similar to those previously reported that never-smoker lung cancer occurs more frequently in women and East Asians, usually involving distal airways with the most common histological subtype of adenocarcinoma (Sun al., 2007; Yang et al., 2011; Liu et al., 2000; Liam et al., 2013). The pathogenesis of lung cancer in never-smoker are not well-understood. Several studies described the relationships between second-hand smoke, radon exposure, indoor air pollutants from cooking oil, and the smoke from burning charcoal, with the occurrence of lung cancer in never-smokers (Yang et al., 2011; Sun et al., 2007; Wakelee et al., 2007). The role of estrogens and other female hormones in the development of lung cancer in the female, never-smoker is uncertain and controversial. Wu et al., (2005) discovered that the expression of the estrogen-receptor beta was more common in a non-small cell lung carcinoma in never-smoker compared to the smoker. Based on in vitro study by Márquez-Garbán et

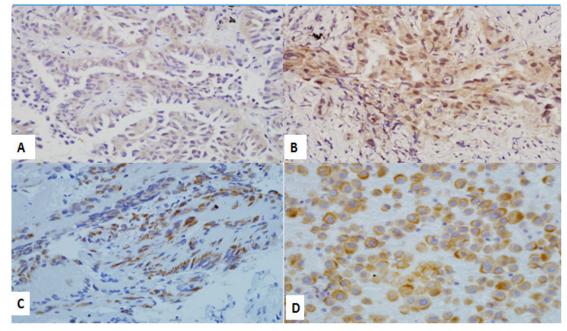

Figure 2. Immunohistochemistry Result for the E746-A750 Deletion in Exon 19 of the EGFR Gene. (A) tissue biopsy, score 1+, weak staining in \geq 10% of tumor cells (x400 magnification), (B) tissue biopsy, score 2+, moderate staining, in \geq 10% of tumor cells (x400 magnification).(C) tissue biopsy, score 3+, strong staining, in \geq 10% of tumour cells (x400 magnification), (D) pleural fluid cytology (cell block), score 3+ (x400 magnification).

al., (2009), estrogen stimulates the growth of human nonsmall cell lung carcinoma. However, a randomized controlled trial by Chlebowski et al., (2010) showed there was no increase in the risk of lung cancer and mortality rate in women who received estrogen compared to placebo. We also found out that the frequency of EGFR gene mutations in lung adenocarcinoma was higher in the never-smoker (69.7%) compared with the patient with previous tobacco exposure (15.3%), which was concordant with other previous studies. Driver genes that are involved in lung carcinogenesis are EGFR, KRAS, BRAF, HER2, AKT1, NRAS, PIK3CA, MEK1, EML4-ALK, and MET amplification (Lindeman et al., 2018). One of the most significant molecular differences in never-smoker and smoker lung adenocarcinoma is EGFR gene mutations. EGFR gene mutations are seen in up to 40% of never smoker, compared to 1% in the smoker, while KRAS mutation is almost exclusively limited to smoker's lung cancer (Yang et al., 2011; Sun et al., 2007; Sonobe et al., 2005; Travis et al., 2015). EGFR is a transmembrane receptor tyrosine kinase that regulates normal cell survival and cell development. In the mutated form of the tyrosine kinase domain, the receptor activity is dysregulated and allows cancer cells to proliferate and survive (Herbst et al., 2008). Several drugs have been developed to target the receptor activity specifically. EFGR gene mutations lung adenocarcinoma in never-smoker has shown higher response rate and better survival if treated with EGFR tyrosine kinase targeted therapy, compared to smoker or ex-smoker (Pao et al., 2004; Shepherd et al., 2005; Tsao et al., 2005). In our study, the excellent performance of immunohistochemistry was identified in terms of specificity and PPV (100%, respectively); however, it has low sensitivity and NPV (40% and 76.9% each). Through various literature searches, our result showed a similar trend with the previous studies. The specificity value of immunohistochemistry was reported as 96.1 to 100%, with a wide range of sensitivity levels, from 40% to 94.1% (10-13, 28). The antibody used in this study was specific in the detection of E746-A750 deletion in exon 19 of the EGFR gene. No false-positive result was observed in the patient with exon 21 mutation or wild-type. Because of the high specificity rate, the immunohistochemistry test is reliable and could be performed in selective conditions, as discussed below. In Asian countries, the documented rate of EGFR gene mutations is higher compared to Western populations (Liam et al., 2013). Thus, all lung adenocarcinoma cases in Malaysia should be tested for EGFR gene mutations. There are only a few recognized molecular laboratories in this country that routinely performed EGFR gene mutations testing. The molecular test is not readily available and accessible at all times. Immunohistochemistry can be used in cases where molecular testing cannot be performed due to financial limitations. Furthermore, in cases with suboptimal tissue available for DNA amplification, either due to low tumor contents or decalcified tissue from bone metastasis, immunohistochemistry can be performed as a screening tool for the detection of the EGFR gene mutations. Immunohistochemistry is also recommended in the case of a critically-ill patient where urgent identification of the

EGFR gene mutations and early initiation of targeted therapy are strongly needed. Immunohistochemistry can provide faster results than the PCR-based method may require at least 10 to 21 days to completion of the test. Immunohistochemistry performance, according to our data, showed low sensitivity and NPV value. We used a commercially available mutation-specific antibody to detect exon 19 deletion, involving only E746-A750 deletion. The selection of the antibody was based on the local data by Liam et al., (2013), which reported that the most common EGFR gene mutations in Malaysia were exon 19 (23.5%) followed by exon 21 (14.9%). Another study by Roengvoraphoj et al., (2013) showed up to 80 to 90% of the EFGR gene mutations in lung adenocarcinoma are short in-frame deletions in exon 19 and a specific point mutation in exon 21 at codon 858. Cheng et al., (2012) described there are over 20 variants of exon 19 deletions, with the most common, including E746-A750 deletion, L747-T751insS deletion, and L747-P753insS deletion. Thus, the lower sensitivity result of the immunohistochemistry test in our study was not surprising. The antibody was likely unable to detect other variants of exon 19 deletions. To overcome this, the application of multiple antibody panels, which can detect other variants of exon 19 deletions, is another method to increase the sensitivity level. However, the use of multiple antibodies will consume more tissue and not cost-effective. Based on the low sensitivity and NPV, immunohistochemistry is inferior compared to the standard molecular method for EGFR gene mutation testing. Patients with a negative immunohistochemistry test still have a high probability of harboring EGFR gene mutations based on our findings; thus, a confirmatory test by a molecular method is mandatory. The major limitation of this study was during the pre-analytical phase. There were 58 cases with scanty diagnostic material, inadequate for further immunohistochemistry testing. The majority of cases were diagnosed as Stage III and IV, with no resected specimen received, and diagnostic material was mainly from a small tissue biopsy and cytology. The same specimen was subjected for routine H&E staining, immunohistochemistry test for differentiation of either squamous or adenocarcinoma, and molecular testing to a reference molecular laboratory. The latter test requires at least ten unstained slides. Thus, only a minimal amount of tissue left in the paraffin blocks for the research purpose. Based on the recommendation by Nor Salmah B, Mardiana AA, Ruzi H, Rose A, Noor Kaslina MK et al., (2018), for tissue optimization in lung carcinoma cases, they proposed multiple levels of the tissue as follows; Level-1 for H&E, followed by two unstained slides on poly-l-lysine, Level-2 H&E, another two unstained slides on poly-l-lysine, six unstained slides for EGFR gene mutations testing, and Level-3 for H&E. We believed that if we applied a standardized protocol for tissue utilization during the initial diagnostic process, more tissue would be available for future research work. Also, the optimization process of the primary antibody was challenging. The main issue was to identify the ideal dilution and incubation time. Based on the manufacturer's guidelines, the primary antibody dilution was 1:100 with 1-hour incubation time.

We were unable to detect any positive cells during several trials according to the suggested protocol. We did multiple literature searches, but most of the previous studies used an automated method, while we were using a semi-automated technique. We modified a few techniques applied by different authors (Kitamura et al., 2010; Brevet et al., 2010), and finally managed to get a satisfactory result. Due to multiple trials for the optimization process, we had limited primary antibody to test on the tissue samples.

In conclusion, the immunohistochemistry test has shown excellent specificity, however, with low sensitivity in the detection of the most common EGFR gene mutation in a series of primary lung adenocarcinoma cases. Although a low sensitivity rate was observed, the test can be used in certain conditions such as critically-ill cases that require urgent tyrosine kinase therapy, low cellularity, and poor-quality samples and in financially-limited conditions. Immunohistochemistry is a rapid test, easily interpreted, and cost-effective, but its role is limited since it is unable to detect other variants of the EGFR gene mutations. Overall, immunohistochemistry can be used as an adjunct to the molecular method in identifying the EGFR gene mutations in lung adenocarcinoma.

Author Contribution Statement

Nurul Shuhada:runned the labwork, collected data and analyzed data. Anani Aila: designed study,edited final version and reviewed the paper. All authors read an approved the final version.

Acknowledgments

The study protocol was approved by the Human Research Ethical Committee (HREC) protocol code USM/JEPeM/ 17010050. This study was supported by Geran Penyelidikan USAINS 2016 [401/PPSP/3410015] and Tabung Insentif Pembangunan Pengajian Siswazah PPSP 2019 [308/AIPPSP/415403].

Declaration of Competing Interest

The authors confirm that there are no relevant financial or non-financial competing interests to report and no conflicts of interest to declare.

References

- Abeer I, Khan S, Hasan MJ, Hussain M (2021). EGFR and HER2neu expression in gall bladder carcinoma and its association with clinicopathological parameters - An Institutional Experience from North India. Asian Pac J Cancer Biol, 6, 57-65.
- Alberg AJ, Brock MV, Ford JG, Samet JM, Spivack SD (2013). Epidemiology of lung cancer: Diagnosis and management of lung cancer, 3rd ed: American College of Chest Physicians Evidence-Based Clinical Practice Guidelines. *Chest*, 143, 1223-45.
- Azizah AM, Noor Hashimah A, Yusof KM, et al (2018). Malaysian study on cancer survival (myscan). National Cancer Institute, **4**, 10-20.
- Azizah AM, Nor Saleha IT, Noor Hashimah A, Asmah ZA,

Epidermal Growth Factor Receptor Gene Mutation Detection

- Mastulu W (2016) . Malaysian National Cancer Registry Report 2007-2011, Malaysia Cancer Statistics, Data and Figure. Putrajaya: National Cancer Institute, **11**, pp 16-42.
- Bray F, Ferlay J, Soerjomataram I, et al (2018). Global cancer statistics 2018: GLOBOCAN estimates of incidence and mortality worldwide for 36 cancers in 185 countries. *CA Cancer J Clin*, 68, 394-424.
- Brevet M, Arcila M, Ladanyi M (2010). Assessment of EGFR mutation status in lung adenocarcinoma by immunohistochemistry using antibodies specific to the two major forms of mutant EGFR. *J Mol Diagn*, **12**, 169-76.
- Chabot-Richards D, Buehler K, Vasef MA (2015). Detection of epidermal growth factor receptor (EGFR) exon 19 E746-A750 deletion and EGFR exon 21 point mutations in lung adenocarcinoma by immunohistochemistry: A comparative study to EGFR exons 19 and 21 mutations analysis using PCR followed by high-resolution melting and pyrosequencing. *J Histotechnol*, **38**, 56-62.
- Cheng L, Alexander RE, Maclennan GT, et al (2012). Molecular pathology of lung cancer: Key to personalized medicine. *Mod Pathol*, **25**, 347.
- Chlebowski RT, Anderson GL, Manson JE, Schwartz AG, Wakelee H, Gass M, et al (2010). Lung cancer among postmenopausal women treated with estrogen alone in the women's health initiative randomized trial. *J Natl Cancer Inst*, **102**, 1413-21.
- Herbst RS, Heymach JV, Lippman SM (2008). Lung cancer. N Engl J Med. 359, 1367-80.
- Hitij NT, Kern I, Sadikov A, et al (2017). Immunohistochemistry for EGFR mutation detection in non small-cell lung cancer. *Clin Lung Cancer*, 18, 187-96.
- Izadian Z, Bahrami N, Naji T, Mohamadnia A (2017). Surveying the expression of CDH1 and EGFR genes in patients with anthracosis and its relationship with lung carcinoma. *Asian Pac J Cancer Care*, **2**, 65.
- Kitamura A, Hosoda W, Sasaki E, Mitsudomi T, Yatabe Y (2010). Immunohistochemical detection of EGFR mutation using mutation-specific antibodies in lung cancer. *Clin Cancer Res*, 16, 3349-55.
- Lee JC, Hung J-Y, Kim Y-C, et al (2021). Real-world treatment patterns in patients with EGFR mutation-positive NSCLC receiving a first-line, first- or second-generation EGFR tyrosine kinase inhibitor in South Korea and Taiwan. *Asian Pac J Cancer Biol*, **6**, 123-32.
- Liam C-K, Pang Y-K, Leow C-H, Poosparajah S, Menon A (2006). Changes in the distribution of lung cancer cell types and patient demography in a developing multiracial Asian country: experience of a university teaching hospital. *Lung Cancer*, **53**, 23-30.
- Liam CK, Wahid MIA, Rajadurai P, Cheah YK, Ng TSY (2013). Epidermal growth factor receptor mutations in lung adenocarcinoma in Malaysian patients. *J Thorac Oncol*, 8, 766-72.
- Lindeman NI, Cagle PT, Aisner DL, et al (2018). Updated molecular testing guideline for the selection of lung cancer patients for treatment with targeted tyrosine kinase inhibitors: Guideline from the college of American Pathologists, the international association for the study of lung cancer, and the association for molecular pathology. *Arch Pathol Lab Med*, **142**, 321-46.
- Liu NS, Spitz MR, Kemp BL, et al (2000). Adenocarcinoma of the lung in young patients. *Cancer*, **88**, 1837-41.
- Márquez-Garbán DC, Chen HW, Goodglick L, Fishbein MC, Pietras RJ (2009). Targeting aromatase and estrogen signaling in human non-small cell lung cancer. *Ann NY Acad Sci*, **1155**, 194-205.
- Nor Salmah B, Mardiana AA, Ruzi H, Rose A, Noor Kaslina

Nurul Shuhada Abdul Hamid and Anani Aila Mat Zin

MK (2018). Tissue optimization for molecular testing in lung carcinoma. Universiti Teknologi MARA. (unpublished data)

- Pao W, Miller V, Zakowski M, et al (2004). EGF receptor gene mutations are common in lung cancers from "never smokers" and are associated with sensitivity of tumors to gefitinib and erlotinib. *Proc Natl Acad Sci U S A*, **101**, 13306-11.
- Ragazzi M, Tamagnini I, Bisagni A, et al (2016). Diamond: Immunohistochemistry versus sequencing in EGFR analysis of lung adenocarcinomas. *J Clin Pathol*, 69, 440-7.
- Roengvoraphoj M, Tsongalis GJ, Dragnev KH, Rigas JR (2013). Epidermal growth factor receptor tyrosine kinase inhibitors as initial therapy for non-small cell lung cancer: Focus on epidermal growth factor receptor mutation testing and mutation-positive patients. *Cancer Treat Rev*, **39**, 839-50.
- Seo AN, Park TI, Jin Y, et al (2014). Novel EGFR mutation-specific antibodies for lung adenocarcinoma: Highly specific but not sensitive detection of an E746_A750 deletion in exon 19 and an L858R mutation in exon 21 by immunohistochemistry. *Lung Cancer*, 83, 316-23.
- Shepherd FA, Rodrigues Pereira J, Ciuleanu T, et al (2005). Erlotinib in previously treated non–small-cell lung cancer. *N Engl J Med*, 353, 123-32.
- Sonobe M, Manabe T, Wada H, Tanaka F (2005). Mutations in the epidermal growth factor receptor gene are linked to smoking-independent, lung adenocarcinoma. *Br J Cancer*, **93**, 355-63.
- Sun S, Schiller JH, Gazdar AF (2007). Lung cancer in never smokers - a different disease. Nat Rev Cancer, 7, 778.
- Torre LA, Bray F, Siegel RL, et al (2015). Global cancer statistics, 2012. CA Cancer J Clin, 65, 108-287.
- Travis William D, Brambilia E, Marx A, Nicholson A (2015). WHO Classification of Tumours of The Lung, Pleura, Thymus and Heart, 4th Ed. France: Lyon: International Agency for Research on Cancer, 10, pp 1243-60.
- Tsao AS, Tang XM, Sabloff B, et al (2006). Clinicopathologic characteristics of the EGFR gene mutation in non small cell lung cancer. *J Thorac Oncol*, **1**, 231-9.
- Tsao MS, Sakurada A, Cutz JC, et al (2005). Erlotinib in lung cancer Molecular and clinical predictors of outcome. *N Engl J Med*, **353**, 133-44.
- Wakelee HA, Chang ET, Gomez SL, et al (2007). Lung cancer incidence in never smokers. *J Clin Oncol*, **25**, 472-8.
- Wu CT, Chang YL, Shih JY, Lee YC (2005). The significance of estrogen receptor B in 301 surgically treated non-small cell lung cancers. *J Thorac Cardiovas Surg*, **130**, 979-86.
- Yang P (2011). Lung cancer in never smokers. Semin Respir Crit Care Med, 32, 10-21.



This work is licensed under a Creative Commons Attribution-Non Commercial 4.0 International License.