RESEARCH ARTICLE

Annexin A2 and CD105 Expression in Pancreatic Ductal Adenocarcinoma is Associated with Tumor Recurrence and Prognosis

Ya-Kai Huang^{1*}, Hong Liu², Xin-Zheng Wang³, Shan Zhu³

Abstract

To investigate the value of expression of annexin A2, microvessel density (MVD) and CD105 in pancreatic ductal adenocarcinoma (PDAC) tissues and adjacent normal tissues, immunohistochemical staining was used. The positive expression rate of Annexin A2 and the MVD in pancreatic ductal adenocarcinoma tissues was higher than that in in adjacent normal tissues (p<0.005). Expression of Annexin A2 and MVD correlated with histological grade (p<0.05). MVD of cancers in TNM stage IIb was higher than that in TNM stageI~IIa (p<0.026). Cancerous tissues with Annexin A2 staining grade 3+ had lower MVD than the tissues with the other Annexin A2 staining grade (p<0.05). Patients with high MVD had worse prognosis. However , our study did not confirm Annexin A2 was an independent risk factor for patients with PDAC. We confirmed MVD labeled by CD105 was an independent risk factor for patients with PDAC and had moderate predictive value of prognosis.

Keywords: Pancreatic ductal adenocarcinoma - microvessel density - Annexin A2 - CD105

Asian Pac J Cancer Prev, 15 (22), 9921-9926

Introduction

Pancreatic ductal adenocarcinoma (PDAC) is an aggressive disease with an actuarial mortality rate is about 90% (Cheung, 2013), corresponding to the fourth leading cause of cancer death. Worldwide, the incidence of all types of pancreatic cancer (85% of which are PDAC) ranges from 1 to 10 cases per 100, 000 people (Ryan et al., 2014), Accounted for 2% of all malignant tumor incidence in china. At present, The 5-year survival rate of PDAC was only 3-5%, was the lowest in all cancers. Annexin A2 (ANXA2) also known as LPC2, LIP2, P36, was a member of annexin family. Annexin A2 has been considered to participate in a range of physiological processes, including anti-inflammatory, anti-coagulation, , exocytosis, endocytosis and signal transduction, cellproliferation, diffrentiation, and apoptosis (Gurluler et al., 2014).

The disorder of Annexin A2 expression is related to the tumorigenesis in a variety of tumor, The data shows Annexin A2 play an important role in the process of tumor invasion and metastasis, and could be used as predictor biomarker of cancer (Alonso-Alconada et al., 2014). Microvessel density (MVD) is the most recognized indicator to evaluate angiogenesis of solid tumors, CD105 (endoglin) was a high affinity coreceptor for transforming growth factor (TGF)- β 1 and TGF- β 3 (Anderson et al., 2013), and was overexpressed in the tumor-associated vascular endothelium where it modulates angiogenesis (Fonsatti et al., 2010; Fujiwara et al., 2013). Immunostaining of CD105 is used to label MVD.

In the present study, we analyzed the expression of Annexin A2 and CD105 in clinical PDAC specimens and explore the association with disease-free survival and overall survival in patients following surgery.

Materials and Methods

Clinical PDAC specimens

Paraffin-embeded cancer specimens and adjacent normal tissues were collected from 51 patients who underwent surgery between February 2007 and April 2010 in the The first hospital of shanxi medical university, all the specimens were fixed in 10% formaldehyde. The histomorphology of all tissue specimens was confirmed by the Department of Pathology, The first hospital of shanxi medical university. Follow-up information for all of the participants was updated every 3 month using telephone interviews and questionnaires. Overall survival (OS) were defined as the interval between dates of surgery and death, and disease-free survival (DFS) is defined as the interval from surgery to the first occurrence of tumor. The diagnosis of recurrence and distant metastasis was based on imaging methods. Tumors were staged according to the tumor-node-metastasis (TNM) classification system (UICC, 2002). Of All the 51 cases randomly retrieved from a prospectively collected database were identified as having no microscopically observable residual tumor

¹Department of General Surgery, Peking Union Medical College Hospital, Chinese Academy of Medical Sciences and Peking Union Medical College, Beijing, ²Department of General Surgery, First Hospital of Shanxi Medical University, Taiyuan, ³First Affiliated Hospital of Henan University of Science and Technology, Luoyang, China *For correspondence: huangyakai@126.com

Ya-Kai Huang et al

(R0). None of them received any preoperative anticancer treatment. Entire tumors were collected. All cases did not received preoperative anticancer treatment, All patients were monitored until September 2013. Treatment were administered according to the NCCN Guideline. 51 cases of patients, 24 cases were male and 27 cases were female, Age 31-78, the median age was 59.15 years old. According to TNM Classification, 16 cases in I, 7 cases in IIA, 28 cases in IIB. According to Histopathological grading, 14 cases in G1, 6 cases in G2, 31 cases in G3. The 1-, 2- and 3-year OS rates were54%, 30%, 20%, respectively. And the 1-, 2-, and 3-year DFS rates were 39.2%, 21.6%, and 13.7% at the same time interval, respectively.

This study was approved by the research ethics committees of Shan Xi Medical University. The written informed consent was obtained from each patient before participating in this study according to the committees' regulation

Immunohistochemical assays

Paraffin-embeded tissue specimens were deparaffinized in xylene for 30mins and dehydrated through a graduated alcohol series, Endogenous peroxidase activity was interrupted by 3% H₂O₂ for 15 mins, specimens were rinsed in PBS buffer and microwaved in Citric acid buffer (PH 6.0; 0.01mmol/L) for 15mins to retrieve antigen. Then, the section was washed in PBS buffer for 3 times at room temperature.these sections were incubated with the mouse anti-human Annexin A2 monoclonal antibody (1:100, Santa Cruz)or mouse anti-human CD105 monoclonal antibody (1:100, ZSGB-BIO). All the sections were placed in a moist box at 4°C overnight. And then, the sections were washed by PBS buffer and incubated with Horseradish peroxidase labeled anti-mouse IgG (1:400, ZSGB-BIO) for 45mins at room temperature, then, Join the DAB chromogenic agent. Appropriate positive and negative control groups were set in each experiment.

Evaluation of staining

The tissue specimens were viewed separately by two pathologists without prior knowledge of the clinical or clinicopathological status of the specimens. The decision criteria of Annexin A2 protein expression: Positive cells appeared as the cytoplasm and cell membrane was stuned brown or light brown, the immunoreactivity score (IRS) system was based on the proportion and intensity of positively stained cancer cells: A:Staining intensity: colorless, scored 0;pale yellow, scored 1;yellow, scored 2;brown, scored 3.B:Number of positive cells, none, scored 0; $\leq 25\%$, scored 1; 26%~50%, scored 2; $\geq 51\%$, scored 3. The sum of A and B is the final score, the staining grade was classfied as negative (-, 0 score), weak (1+, 1-2 score), moderate (2+, 3-4 score) or strong (3+, 5-6 score). "+"-"3+" was defined as positive immunohistochemical staining. The strategy of counting MVD labeled by CD105: At first, Selecting the most abundant three areas of tumor microvascular number under low magnification (40X), Then, counting the number of tumor microvascular in the above three different areas under high magnification (400X), All brown individual endothelial cells or endothelial cell clusters, as long as they were

Separated from the adjacent capillaries, tumor cells, or other connective tissue apart, they were considered as a separate Microvessel, except for the vessels it's Lumen is greater than eight red blood cell diameter or had wall smooth muscle.

Statistical analysis

All statistical analyses were performed with SPSS 19.0 software, The expression of Annexin A2 and it's correlation was analyzed by Chi-square test, rank-sum test and Fisher's exact probability method; MVD was expressed as average±standard deviation (x±sd), to check up the data of all groups with normal test and ANOVA, it's correlation was analyzed by t-test and variance analysis, ROC curves was performed to assess the cut-off value of MVD in PDAC prognosis analysis. Spearman rank correlation was performed to assess the relationship between two markers. Survival curves were estimated using the Kaplan-Meier method, and differences in survival distributions were evaluated by the log-rank test. Cox's proportional hazards modeling of factors potentially related to survival was performed to identify factors that might have a significant influence on survival. Differences with a p value of 0.05 or less were considered statistically significance

Results

Annexin A2 Staining

In pancreatic ductal adenocarcinoma and it's association with Clinicopathological Characteristics.

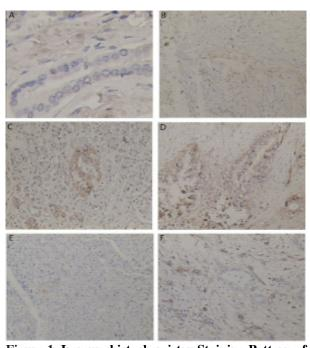

Figure 1. Immunohistochemistry Staining Pattern of Annexin A2 and CD105 in PDAC and Adjacent Normal tissues A. The expression of Annexin A2 in adjacent normal tissues (400×); B Weak positive staining (+) of Annexin A2 in PDAC tissues (100×); C Moderate positive staining (2+) of Annexin A2 in PDAC tissues (100×); D Strong positive staining (3+) of Annexin A2 in PDAC tissues; E The expression of CD105 in PDAC tissues(100×); F The expression of CD105 in adjacent normal tissues (100×)

Table 1. Relationship	p between Annexin A2 ar	nd CD105 and Clinicon	athological Features
Tuble It Relationshi		ia ob i ve ana omneop	amorogrear r carares

		n	Annexin A2 染色		Р	MVD	Р
			0	+~3+			
Tumor tissue		51	6	45	< 0.005	11.24±3.18	< 0.01
Adjacent normal tissue		51	34	17		1.08 ± 1.163	
Histopathological grading	G1	14	4	10	=0.029	8.29±2.43	< 0.05#
	G2	6	1	5		10.50±2.59	<0.05☆
	G3	31	1	30		12.71±2.82	<0.05
TNM stage	I~II ^a	23	5	18	0.079	10.17±2.807	0.026
	$\Pi^{\rm b}$	28	1	27		12.14±3.214	

□: G3versus G1, G2; #: G1versus G2; ☆: G2versusG3; △: G3 versus G1(#, ☆, △: SNK variance analysis method) 100.0

Table 2. Annexin A2 Expression in Tumor and Adjacent **Normal Tissues**

		0 0	sum	Т	Р	- 75.(
1+	2+	3+				/ 510
10	20	15	45	1685	< 0.05	
15	2	0	17	268		
25	22	15	62			50.0
	1+ 10 15	1+ 2+ 10 20 15 2	$ \begin{array}{cccccccccccccccccccccccccccccccccccc$	1+ 2+ 3+ 10 20 15 45 15 2 0 17	$\begin{array}{cccccccccccccccccccccccccccccccccccc$	$\begin{array}{cccccccccccccccccccccccccccccccccccc$

Table 3. The Correlation between Annexin A2 **Expression and MVD** 25

Group	Annexin A2	n	MVD	F	Р
	staining grading				
1	0	6	11.67±2.51	13.182	< 0.05
2	1+	10	12.3±3.19		
3	2+	20	13.0±1.75		
4	3+	15	8.0±2.67		
* A NIOWA					

*ANOVA

Annexin A2 staining in PDAC tissue was localized at the cell membranes (Figure 1 B~D). Among the 51 PDAC specimens, negative (-) Annexin A2 staining was examined in 6 specimens, weak positive (1+) Annexin A2 staining was examined in 10 specimens, moderate positive (2+) Annexin A2 staining was examined in 20 specimens and strong positive (3+) Annexin A2 staining was examined in 15 specimens. On the contrary, in the 51 adjacent normal tissues, negative (-), weak positive (1+) and moderate positive (2+) Annexin A2 staining was examined in 34 specimens, 15 specimens and 2 specimens, respectively. Strong positive (3+) staining was not detected. The Annexin A2 Expression percentage in tumor tissues was 88.2% (45/51), Is significantly higher than that in adjacent normal tissues (33.3%, 17/51) (p<0.005) (Table 1, Table 2). Annexin A2 expression was associated with histopathological grading, Annexin A2 expression in G3 tissues is stronger than that in G1 and G3 tissues (p=0.029) (Table 1). However, Annexin A2 staining was not related to TNM classification of PDAC (p=0.079).

CD105 staining

CD105 staining in PDAC tissue was only localized at the cytomembrane and cytoplasm of new Vascular endothelial cells (Figure 1F), These new Vascular endothelial cells mainly located in the edge of cancer tissue and the The lumen formed by them is not obvious (Figure 1E). The mean MVD in PDAC specimens was 10.54±3.35, was greater than that in adjacent normal tissues (1.08±1.163, p<0.05) (Table 1). MVD in PDAC specimens was associated with histopathological grading,

0			-		
Table 4	Dolotionchi	- botwoon	MVD	nd Differer	•
Table 4.	<u>- Actauonsin</u>	Detween		mu Differei	π
	Relationshi 63 A2 Staining				
Annexin	- A2 Stainfig	(fradi <i>tila</i> 3			
1 11110/1111		<u> </u>			

						8				
5.	O Group					dif	Mea fere	25 0	95%CI	30.0
	Annexin Annexin	A2(-) ve	rsus	Annexir	n A2	(1+) -	0.63	3 0.60	9 -3.11~1.84	
	Annexin	A 56-)3 ve	rsus	Annexii	hA2	(2+) -	1.38	3 0.21	8 -3.61~0.85	
n	O ^{Annexin}	A2(-) ve	rsus	Annexii	hA2	354.2	3.66	7 0.00	3 1.35~5.98	
	Annexin	A2(1+)	versi	is Anney	kin A	2(2+) -	0.75	31).3 2	-2.60~1.10	30.0
	Annexin	A2(1+)	versi	is Anney	in A	2(3+)	4.3	0	2.34~6.26	
	Annexin	A2(2+)	vers	is Anney	cin A	2(3+)	5.05	0	3.41~6.69	
5.	Ö ^{LSD test}			20.0						
	the hig	31.3	G3	38.0	con	727	2 ar	31.3	owest in G1	30.0

None

(Table period was (higher man mat in 1-11a period $0.0_{207, \text{rable 1}}$.

The correlation between Annexin A2 expression and MVD in PDA issues: D105 and Annexin A2 evaluated by spearman rank correlation showed significant correlation between two markers (r= -0.443 p=0.001). MVD in signing positive (3+) Annexin A2 staining PDAC specimens Annexin is lower than that in other Annexin A2 staining specimens (20.05), However, MVD in negative, weak and moderate Annexin A2 staining PDAC tissues had no difference (Table 3, Table 4).

Prognostig Impact of Annexin A2 Expression on Overall Survival And Disease-Free Survival

We further analyzed the assosiation of Annexin A2 Expression with overall survival. The median overall survival time and disease-free survival time for all patients was 13.0 months (95%CI: 8.056-17.944 months) and 9months (95%CI: 7.251-10.749 months), respectively. Kaplan-Meier analysis was used to evaluate the overall survival and disease-free survival of patients with pancreatic cancer indicates that: .that patients with Annexin A2 positive tumors $(+\sim3+)$ had indifferent overall survival compared with patients with Annexin A2 negative tumors (Figure 2, Log Rank test: p=0.456), the same with disease-free survival (Figure 2, Log Rank test: p=0.143). The median overall survival time and Disease-Free Survival time of patients with Annexin A2 positive tumors (+~3+)was 13 months (95%CI: 9.756-16.235), 10 months (95%CI: 5.627-14.373), respectively, and the median overall survival time and Disease-Free Survival time patients with Annexin A2 negative tumors was 14.0 months (95%CI: 3.198-24.802), 8months (95%CI: 6.868-9.123), respectively. whereas, the different overall survival was observed in different patients with different positive classification of Annexin A2 positive staining tumors (Log Rank test: p < 0.001), the same with disease-free survival (Figure 2). However, in multivariate analysis,

Ya-Kai Huang et al
Table 5. Multivariate Analysis of Factors Associated with OS and DFS

Factors	OS Multivariate			DFS Multivariate			
	HR	95%CI	Р	HR	95%CI	Р	
Gender TNM stage Histopathological grade MVD (quantitation) Annexin A2 expression	1.236	1.113~1.373	0.838 0.162 0.174 <0.001 0.071	1.227	1.107~1.361	0.915 0.188 0.226 <0.001 0.626	

*COX Regression(LR)

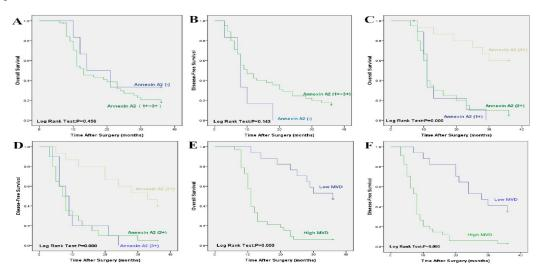

Figure 2. Cumulative Overall Survival (OS) and Recurrence-free Survival (RFS) Curves of Patients with Different Annexin A2 Expression and Low or High Microvessel Density (MVD). (A, B) The Annexin A2 expression was associated with neither OS nor RFS. (C, D) The patients with different positive staining of Annexin A2 had different OS and DFS (log-rank test: P<0.001). (E, F) Low MVD was associated with prolonged OS and RFS(log-rank test: p<0.001).

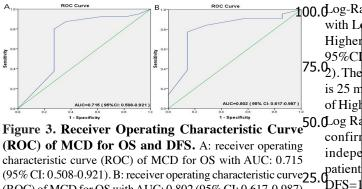

Cox proportional hazards model indicated that Annexin A2 expression was not an independent prognostic factor of overall survival of patients with pancreatic cancer (Table 5).

(ROC) of MCD for OS with AUC: 0.802 (95% CI: 0.617-0.987)

Prognostic impact of MVD on Overall Survival and Disease-Free Survival

The mean MVD of PDAC was 10.54±3.35, and the cut-off value of MVD was 9.5 with sensitivity for OS and RFS was 80.0%, 77.3% and specificity for OS and DFS was 72.7%, 85.7%, respectively. The area under receiver operating characteristic curve was 0.715 (95%CI: 0.508-0.921) for OS and 0.802 (95%CI: 0.617-0.987) for DFS (Figure 3), indicated that MVD had a moderate predictive value of prognosis for patients with PDAC. The Low MVD was defined as MVD below9.5 or contain 9.5, on the contrary, MVD above 9.5 was defined as High MVD.

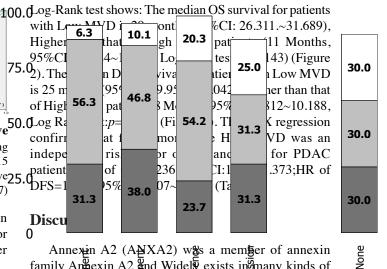

Annexin A2 (ANXA2) was a member of annexin family Anexin A2 and Widely exists in many kinds of cells in the human body (Liu er al., 2014), and had been reported to participate in processes localised to the cell surface including extracellular protease regulation and cell cell interaction (Bharad) aj et al., 2013). Studies had shown that Annexin A2 played an important role in tumorigenessis (Okuse et al., 2062). Annexin A2 tetramers. (AIIt) can^ebe used ♣ co-receptor of t-PA and PLG, to regulate the produce of Plasmi and promote the tumor invasion and was correlated with clinical outcomes (Yang et al., 2014). Annexin A2 is reported to be overexpressed in a variety of cancers including lung cancer, colon cancer, gastric cancer, hepatocellular carcinoma and malignant glioma (Zheng and Jaffee, 2012). Many research showed



that Annexin A2 was a kind of differential protein in pancreatic cancer tissue using proteomics analysis (Shen et al., 2004). Our present study found that Annexin A2 had high expression in PDAC tissues compared with adjacent normal tissues and was associated with pathological grade of PDAC, indicating that Annexin A2 may be used as a diagnostic marker of PDAC. Ercument Gurluler, et al verified the promise of serum levels of Annexin A2 as a distinct biomarker with diagnostic value in patients with colon cancer (Gurluler et al., 2014). We speculated that Annexin A2 was an important role in tumor invasion and could be used as a target for the treatment of PDAC. However, the present study showed that the Annexin A2 was not an independent risk factor for patients with PDAC, The finding may be attributed to little scale of patients in our study. As a result, a research with larger scale of patient should be performed in the future.

CD105 (Endoglin) was a member of transforming growth factor β (TGF β) superfamily, Related to angiogenesis and maintaining vascular. CD105was highly expressed on endothelial cells of nascent tumor blood vessels and vascular endothelial cells of the tumor margin and was considered to be an ideal target in tumor therapy to inhibit tumor angiogenesis (Li et al., 2014), CD105 strongly overexpressed in the endothelial cells of arteries and veins surrounding tumor tissues contrasted with tumor cell (Ling et al., 2004), Our experiment confirmed CD105 is mainly expressed in the vascular endothelial cells around tumor tissues. Microvessel density (MVD) in tumor tissues is directly correlated with the prognosis of patients with cancer, some research showed that in breast cancer, cervical cancer and other malignant tumor tissues, MVD labeled by CD105 is better than that labeled by CD34, VIII factor related antigen, Etc. And MVD was associated with survival of patients with prostate cancer, As a consequence, it can be used as an independent prognostic factor (Miyata et al., 2014). The present experiment proved MVD labeled by CD105 in PDAC tissues was obviously higher than MVD in adjacent normal tissue, and was associated with histopathological grading and TNM staging of tumor tissue. MVD increased with exacerbation of histopathological grading, MVD of tumor tissue in TNM IIb stage is higher than that in I~IIa stage, the present study proved MVD maight be an independent risk factor of prognosis for patients with PDAC and had moderate predictive value. Tumor growth and metastasis was depended on angiogenesis, and CD105 is necessary for neovascularization, Azadeh Andisheh Tadbir1 et al. observed that there was a higher expression of CD105 in malignant salivary tumors compared to benign tumor (Tadbir et al., 2012). Fonsatti et al. comfirmed that CD105 monoclonal antibody showed anti-cancer efficiency in breast cancer cells with no serious adverse reaction (Fonsatti et al., 2001), speculated that CD105 may be a target of PDAC treatment to improve the prognosis of pancreatic cancer.

The present study confirmed that there was significant correlation between two markers and MVD in tissues of strong positive (3+) Annexin A2 staining was lower compared with negative (-), weak positive (1+) and moderate positive (2+) Annexin A2 staining, and the difference between negative (-), weak positive (1+) and moderate positive (2+) Annexin A2 staining showed no significance. In consequence of Annexin A2 could promote new blood vessels endothelial cells to form tube-like structure (Kumar et al., 1999; Ling et al., 2004), resulted in decrease of isolated vascular endothelial cells and lower MVD in specimens of strong positive (3+) Annexin A2 staining, Of course, the specific reason and mechanism needed further research.

In conclusion, Annexin A2 overexpressed in PDAC tissues, and was associated with tumor differentiation. And Annexin A2 had correlation with MVD labeled by CD105. PDAC tissues had higher MVD labeled by CD105 than that of adjacent normal tissues, and MVD is associated with histopathology grading and TNM stage. Our study also proved MVD labeled by CD105 was an independent risk factor and had moderate predictive value of prognosis for patients with PDAC.

References

- Alonso-Alconada L, Santacana M, Garcia-Sanz P, et al (2014). Annexin-A2 as predictor biomarker of recurrent disease in endometrial cancer. *Int J Cancer*. [Epub ahead of print]
- Anderson P, Carrillo-Galvez AB, Garcia-Perez A, et al (2013). CD105 (endoglin)-negative murine mesenchymal stromal cells define a new multipotent subpopulation with distinct differentiation and immunomodulatory capacities. *PLoS One*, **8**, 76979.
- Bharadwaj A, Bydoun M, Holloway R, et al (2013). Annexin A2 heterotetramer: structure and function. *Int J Mol Sci*, 14, 6259-305.
- Cheung R (2013). Racial and social economic factors impact on the cause specific survival of pancreatic cancer: a SEER survey. *Asian Pac J Cancer Prev*, **14**, 159-63.
- Fonsatti E, Del Vecchio L, Altomonte M, et al (2001). Endoglin: An accessory component of the TGF-betabinding receptor-complex with diagnostic, prognostic, and bioimmunotherapeutic potential in human malignancies. J *Cell Physiol*, **188**, 1-7.
- Fonsatti E, Nicolay HJ, Altomonte M, et al (2010). Targeting cancer vasculature via endoglin/CD105: a novel antibodybased diagnostic and therapeutic strategy in solid tumours. *Cardiovasc Res*, **86**, 12-9.
- Fujiwara K, Ohuchida K, Ohtsuka T, et al (2013). Migratory activity of CD105+ pancreatic cancer cells is strongly enhanced by pancreatic stellate cells. *Pancreas*, **42**, 1283-90.
- Gurluler E, Guner OS, Tumay LV, et al (2014). Serum annexin A2 levels in patients with colon cancer in comparison to healthy controls and in relation to tumor pathology. *Med Sci Monit*, 20, 1801-7.
- Kumar S, Ghellal A, Li C, et al (1999). Breast carcinoma: vascular density determined using CD105 antibody correlates with tumor prognosis. *Cancer Res*, **59**, 856-61.
- Li Y,Zhai Z,Liu D,et al (2014). CD105 promotes hepatocarcinoma cell invasion and metastasis through VEGF. Tumour Biol.
- Ling Q, Jacovina AT, Deora A, et al (2004). Annexin II regulates fibrin homeostasis and neoangiogenesis *in vivo. J Clin Invest*, **113**, 38-48.
- Liu Y, Myrvang HK, Dekker LV (2014). Annexin A2 complexes with S100 proteins: structure, function and pharmacological manipulation. *Br J Pharmacol*. [Epub ahead of print]
- Miyata Y, Mitsunari K, Asai A, et al (2014). Pathological significance and prognostic role of microvessel density, evaluated using CD31, CD34, and CD105 in prostate

Ya-Kai Huang et al

cancer patients after radical prostatectomy with neoadjuvant therapy. Prostate. [Epub ahead of print]

- Okuse K, Malik-Hall M, Baker MD, et al (2002). Annexin II light chain regulates sensory neuron-specific sodium channel expression. Nature, 417, 653-6.
- Ryan DP, Hong TS, Bardeesy N (2014). Pancreatic adenocarcinoma. N Engl J Med, 371, 1039-49.
- Shen J, Person MD, Zhu J, et al (2004). Protein expression profiles in pancreatic adenocarcinoma compared with normal pancreatic tissue and tissue affected by pancreatitis as detected by two-dimensional gel electrophoresis and mass spectrometry. Cancer Res, 64, 9018-26.
- Tadbir AA, Pardis S, Ashkavandi ZJ, et al (2012). Expression of Ki67 and CD105 as proliferation and angiogenesis markers in salivary gland tumors. Asian Pac J Cancer Prev, 13, 5155-9.
- Yang SF, Hsu HL, Chao TK, et al (2014). Annexin A2 in renal cell carcinoma: Expression, function, and prognostic significance. Urol Oncol. [Epub ahead of print]
- Zheng L, Jaffee EM (2012). Annexin A2 is a new antigenic target for pancreatic cancer immunotherapy. Oncoimmunology, 1, 112-4.

6.3 56.3 31.3 Vewly diagnosed without treatment

100.0

75.0

50.0

25.0

0